

**ATLAS
DE
ANATOMIA DENTAL**

SAM

CONTENIDO

Dentadura Decidua	
Vista anterior del cráneo de un niño.....	1
Vista lateral del cráneo de un niño.....	2
Vista oclusal de los dientes superiores e inferiores Deciduos.....	3
Dentadura Permanente	
Vista anterior de un cráneo adulto.....	5
Vista lateral de un cráneo adulto.....	6
Vista oclusal de los dientes superiores e inferiores Permanentes.....	7
Estructuras de soporte de un diente	
Dibujo esquemático ilustrando una sección longitudinal de un diente y las estructuras de soporte.....	9
Nomenclatura	
Primer Molar Inferior Derecho Permanente Representando un concepto esquemático de las caras y ángulos.....	10
Un Incisivo Superior Derecho Permanente y un Primer Molar Inferior Derecho Permanente. Ilustrando esquemáticamente la división de la corona y raíces en tercios.....	11

PARTE I

DENTADURA PERMANENTE

I

INCISIVOS PERMANENTES

Incisivo Central Superior Derecho Permanente.....	13
Incisivo Lateral Superior Derecho Permanente.....	19
Incisivo Central Inferior Derecho Permanente.....	25
Incisivo Lateral Inferior Derecho Permanente.....	29

II

CANINOS PERMANENTES

Canino Superior Derecho Permanente.....	33
Canino Inferior Derecho Permanente.....	37

III

PREMOLARES

Primer Premolar Superior Derecho Permanente.....	41
Segundo Premolar Superior Derecho Permanente.....	45
Primer Premolar Inferior Derecho Permanente.....	49
Segundo Premolar Inferior Derecho Permanente.....	53

IV

MOLARES PERMANENTES

Primer Molar Superior Derecho Permanente.....	59
Segundo Molar Superior Derecho Permanente.....	63
Tercer Molar Superior Derecho Permanente.....	67
Primer Molar Inferior Derecho Permanente.....	75
Segundo Molar Inferior Derecho Permanente.....	79
Tercer Molar Inferior Derecho Permanente.....	83

PARTE II

DENTADURA DECIDUA

V

INCISIVOS DECIDUOS

Incisivo Central Superior Derecho Deciduo.....	91
Incisivo Lateral Superior Derecho Deciduo.....	95
Incisivo Central Inferior Derecho Deciduo.....	99
Incisivo Lateral Inferior Derecho Deciduo.....	103

VI

CANINOS DECIDUOS

Canino Superior Derecho Deciduo.....	107
Canino Inferior Derecho Deciduo.....	111

VII

MOLARES DECIDUOS

Primer Molar Superior Derecho Deciduo.....	115
--	-----

Segundo Molar Superior Derecho Deciduo.....	119
Primer Molar Inferior Derecho Deciduo.....	123
Segundo Molar Inferior Derecho Deciduo.....	127

DENTADURA DECIDUA

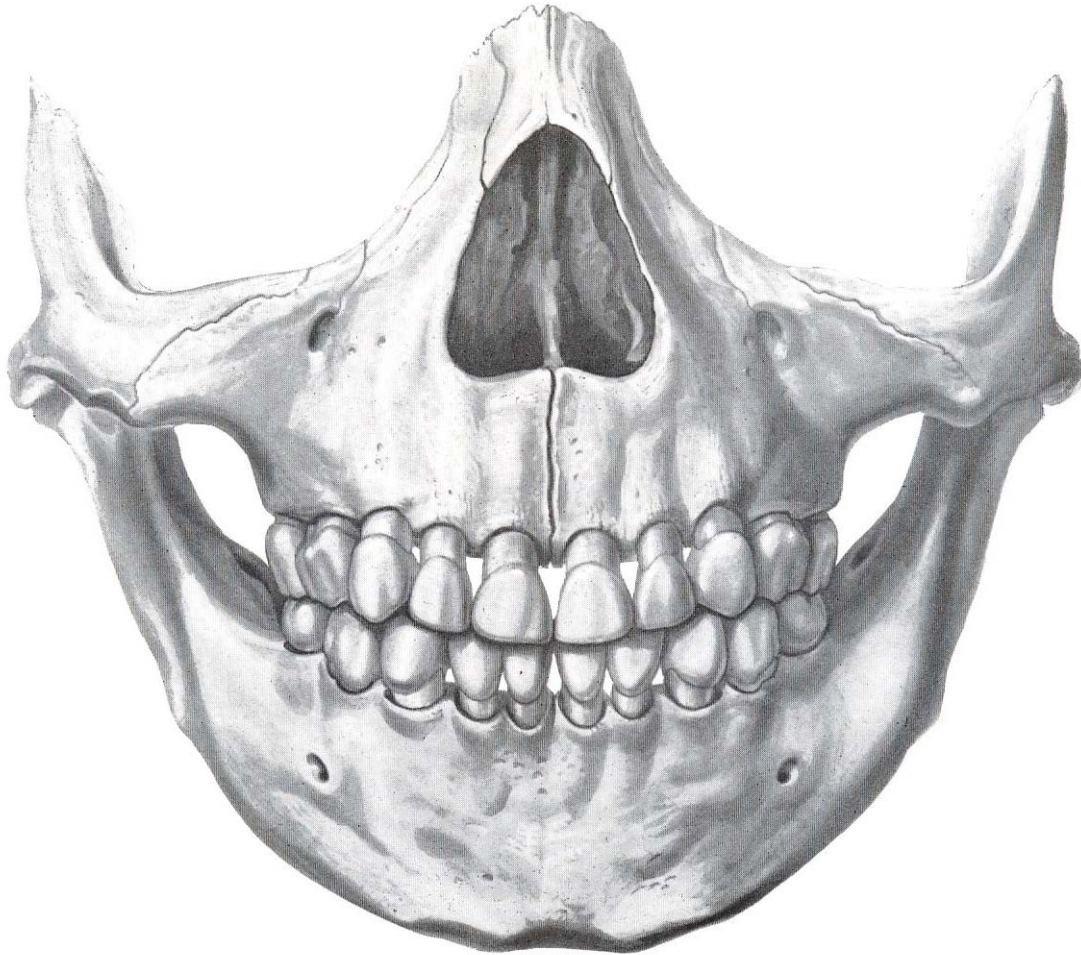

VISTA ANTERIOR DEL CRANEO DE UN NIÑO
ILUSTRANDO LA RELACION DE LOS DIENTES ANTERIORES

LAMINA I



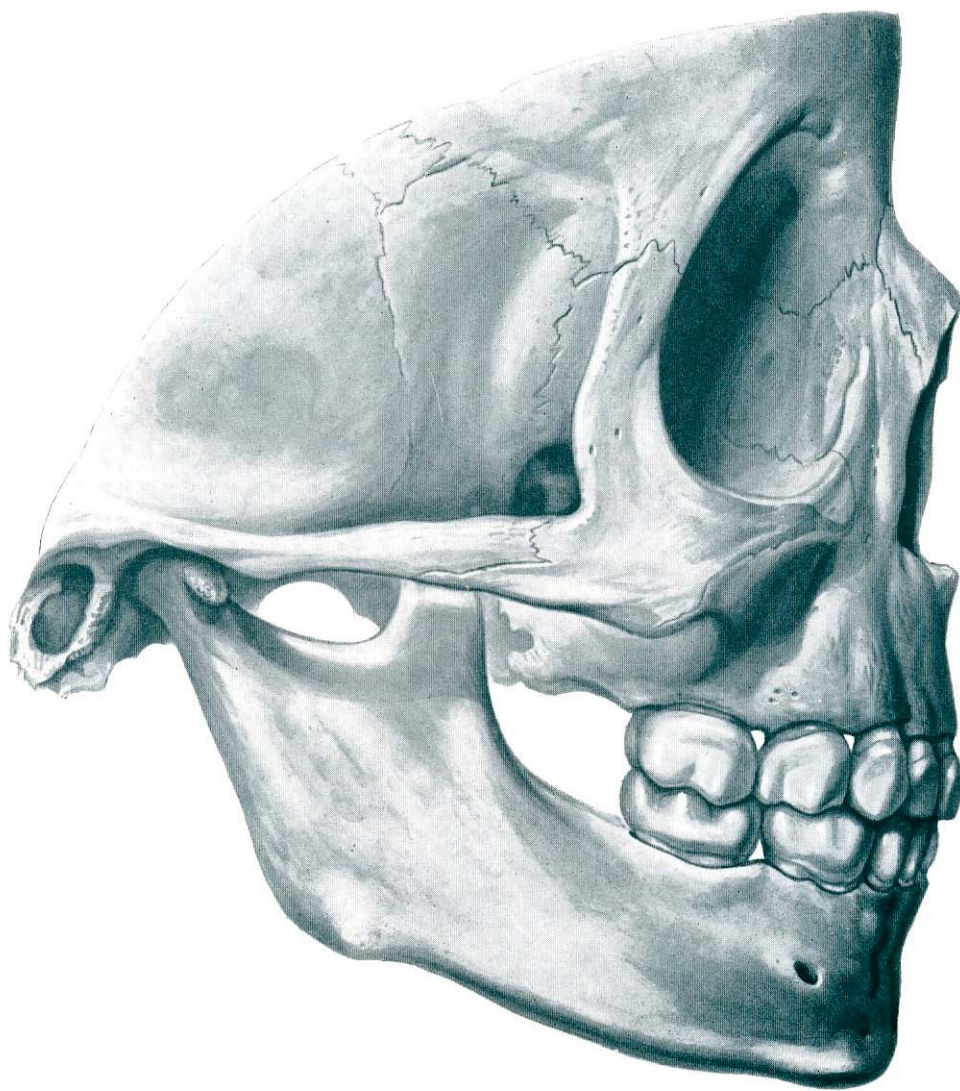

VISTA LATERAL DEL CRANEO DE UN NIÑO
ILUSTRANDO LA RELACION DE LOS DIENTES POSTERIORES
LAMINA II



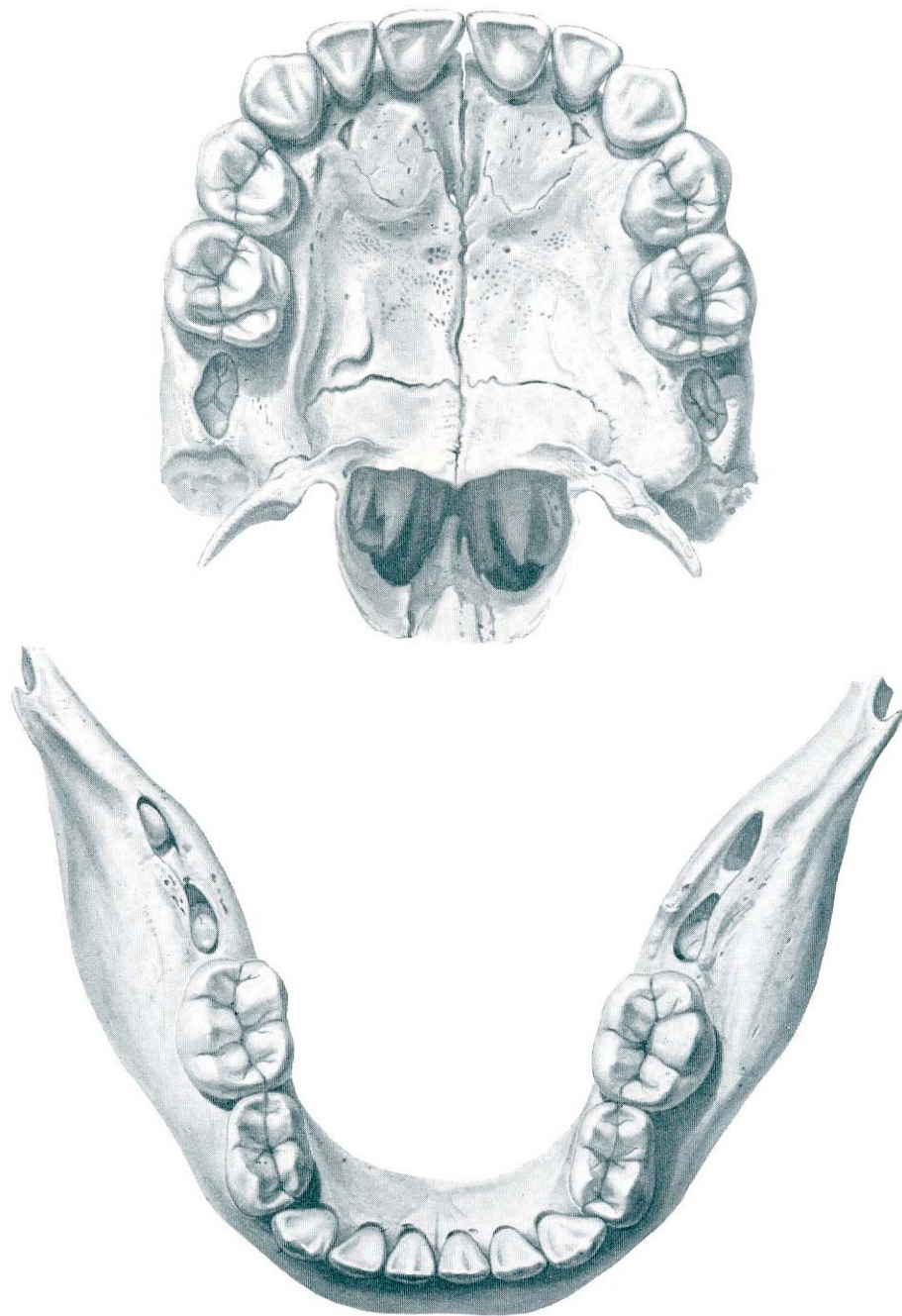

**VISTA OCLUSAL DE LOS DIENTES SUPERIORES E INFERIORES
DECIDUOS**
ILUSTRANDO SU ALINEACION

LAMINA III

DENTADURA PERMANENTE



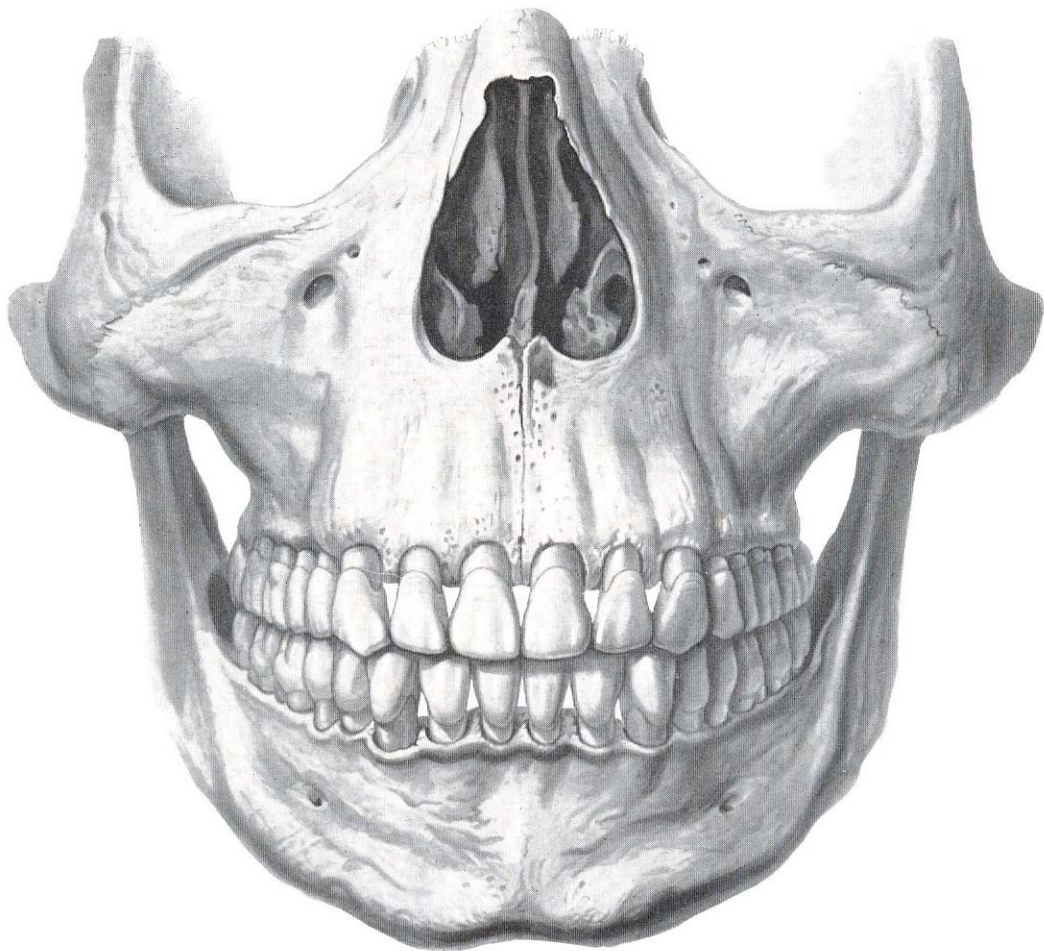

VISTA ANTERIOR DE UN CRANEO ADULTO
ILUSTRANDO LA RELACION DE LOS DIENTES ANTERIORES

LAMINA IV



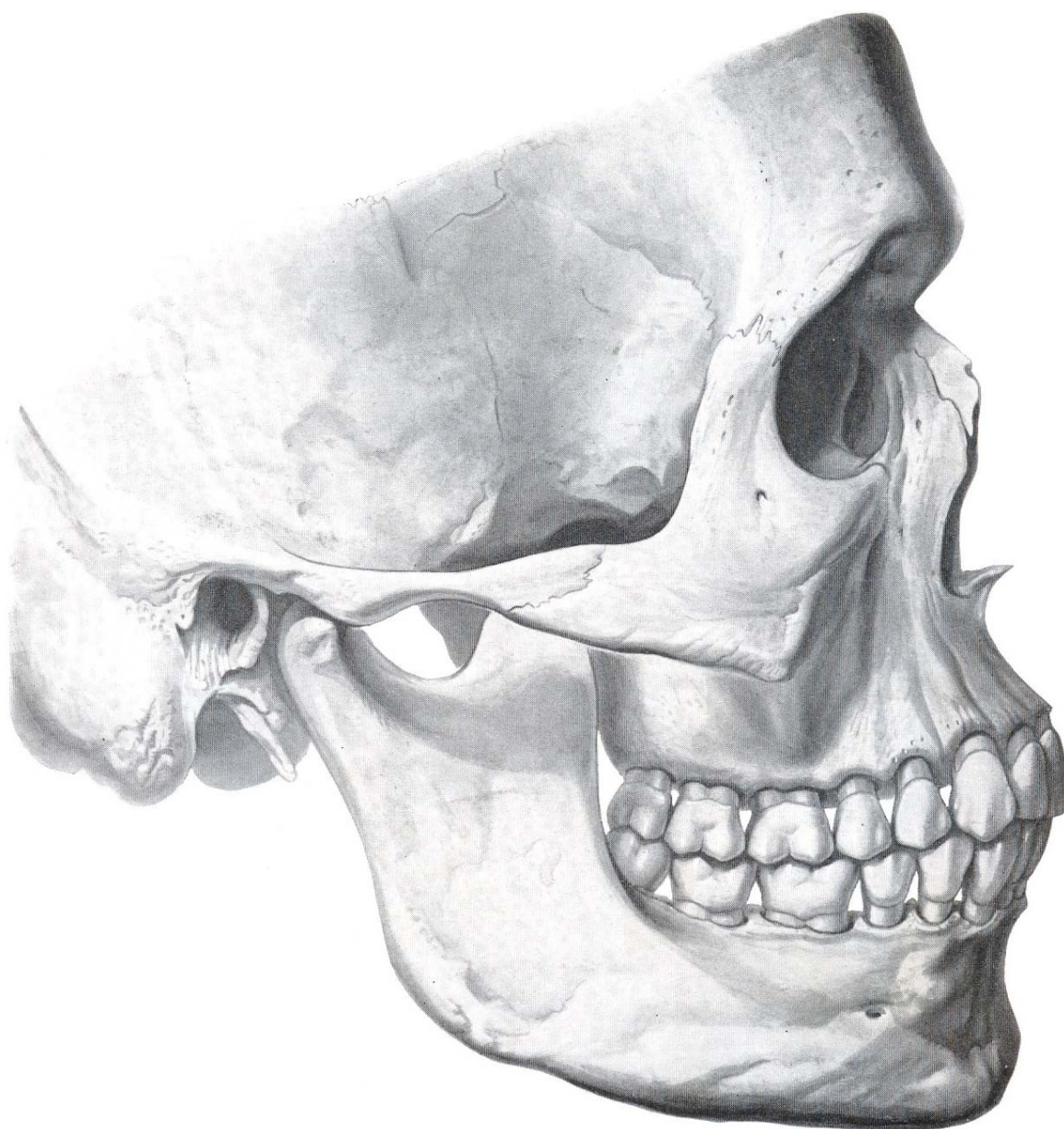

VISTA LATERAL DE UN CRANEO ADULTO
ILUSTRANDO LA RELACION DE LOS DIENTES POSTERIORES

LAMINA V

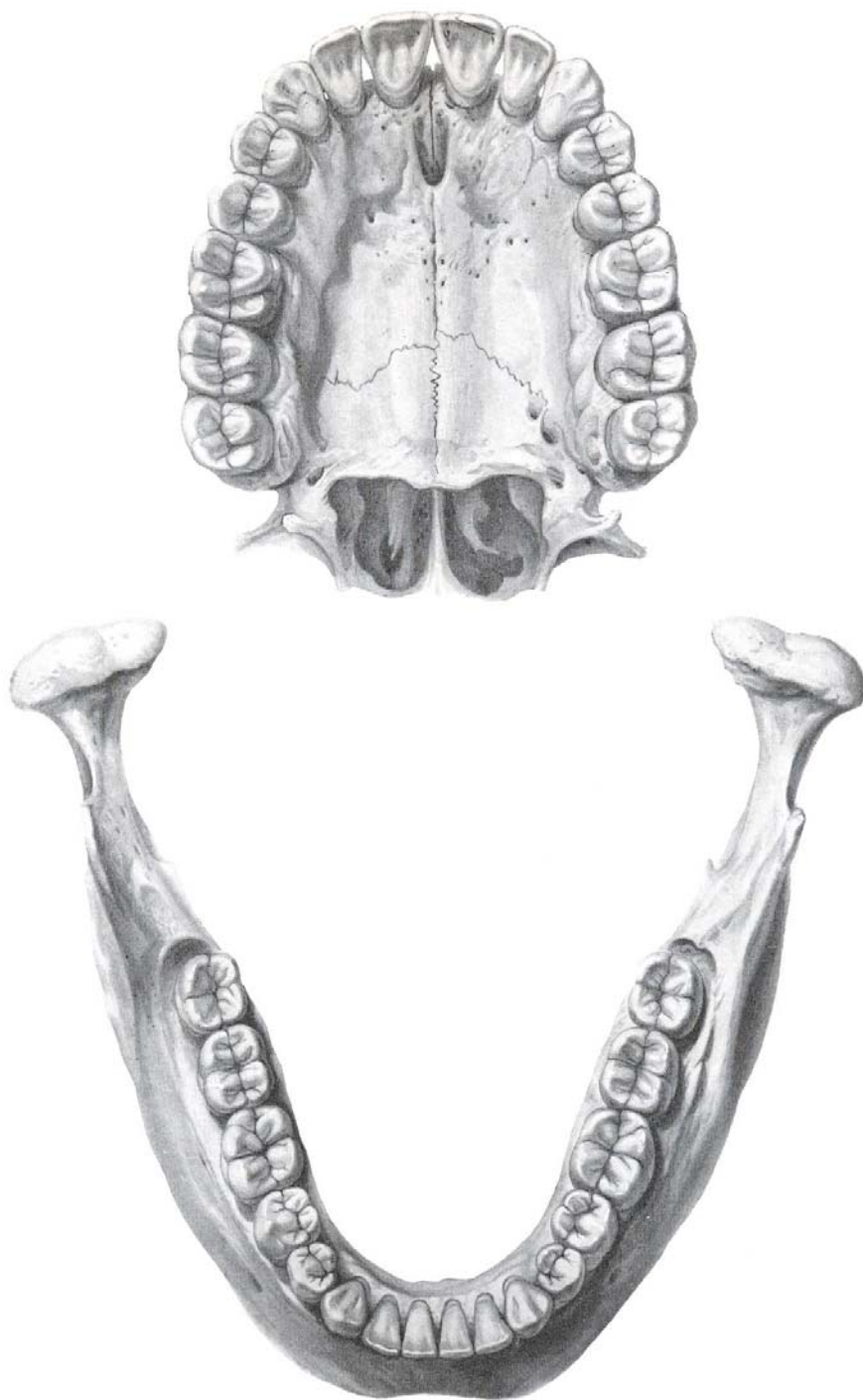

**VISTA OCLUSAL DE LOS DIENTES SUPERIORES E INFERIORES
PERMANENTES**
ILUSTRANDO SU ALINEACION

LAMINA VI

ESTRUCTURAS DE SOPORTE DE UN DIENTE

DIBUJO ESQUEMATICO ILUSTRANDO UNA SECCION LONGITUDINAL DE UN DIENTE Y LAS ESTRUCTURAS DE SOPORTE



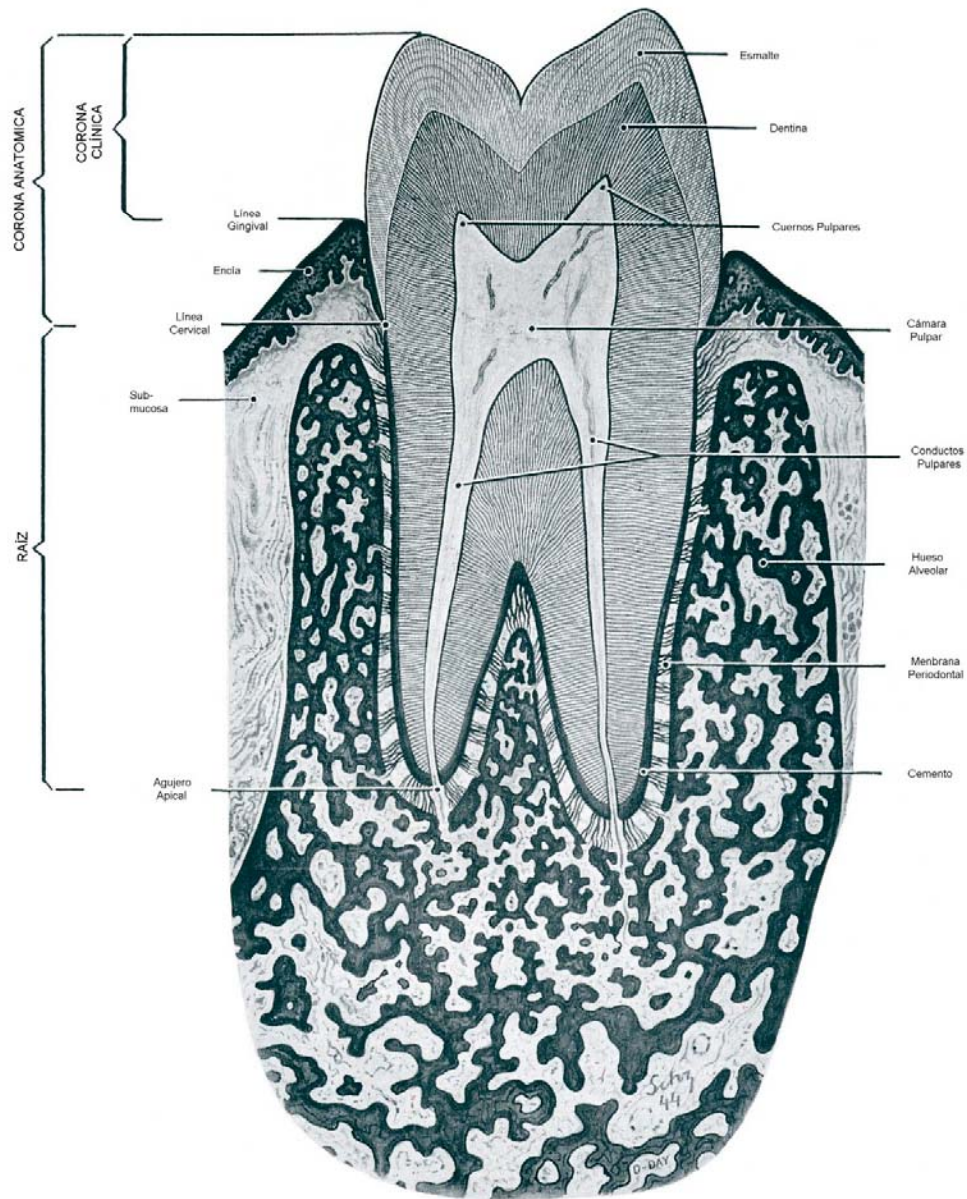

NOMENCLATURA



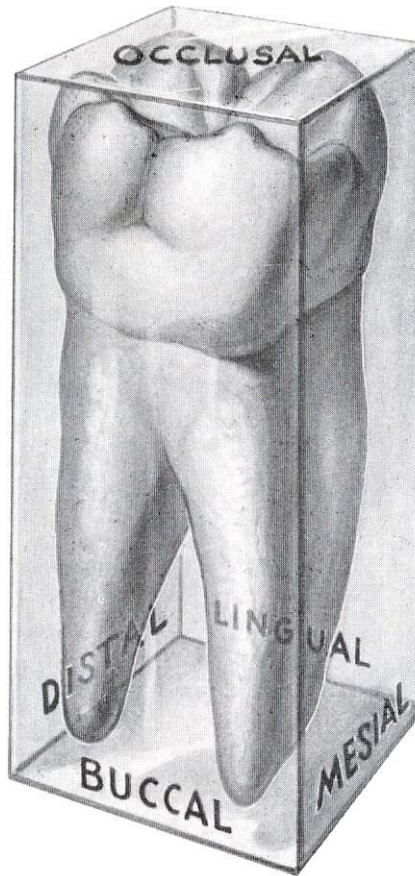

PRIMER MOLAR INFERIOR DERECHO PERMANENTE
REPRESENTANDO UN CONCEPTO ESQUEMATICO DE LAS CARAS Y ANGULOS



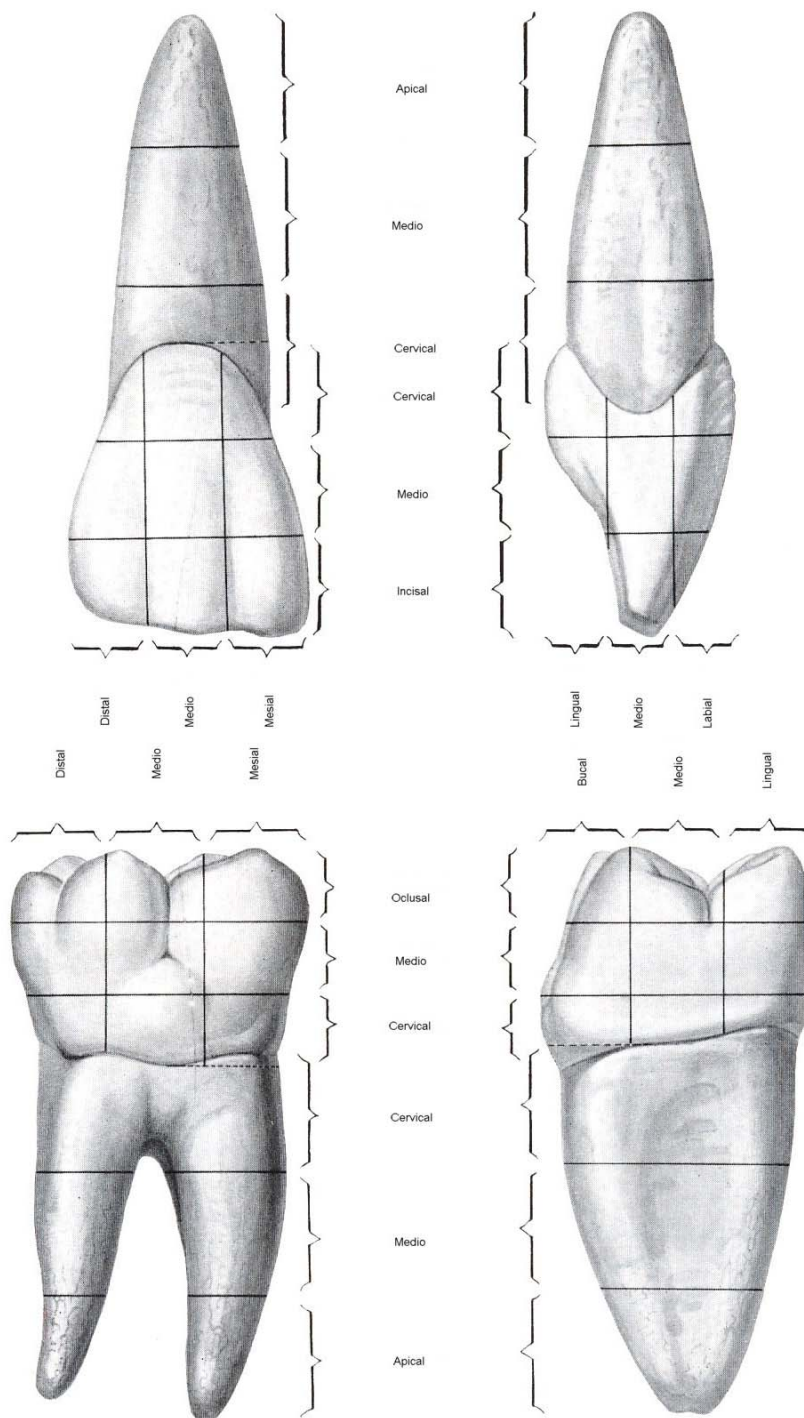

**UN INCISIVO CENTRAL SUPERIOR DERECHO PERMANENTE
Y
UN PRIMER MOLAR INFERIOR DERECHO PERMANENTE
ILUSTRANDO ESQUEMATICAMENTE LA DIVISION DE
LA CORONA Y RAICES EN TERCIOS**

PARTE I

DENTADURA PERMANENTE

I

INCISIVOS PERMANENTES

**INCISIVO CENTRAL SUPERIOR
DERECHO PERMANENTE**

INCISIVO CENTRAL SUPERIOR DERECHO PERMANENTE **BOSQUEJO GRAFICO**



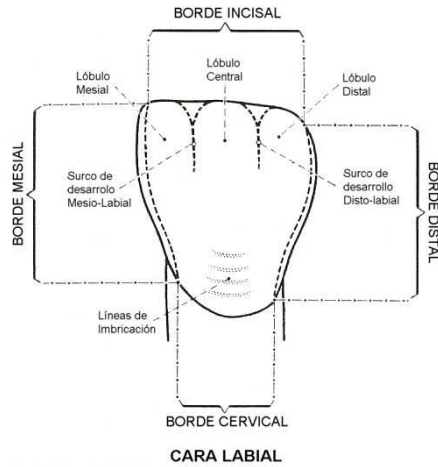

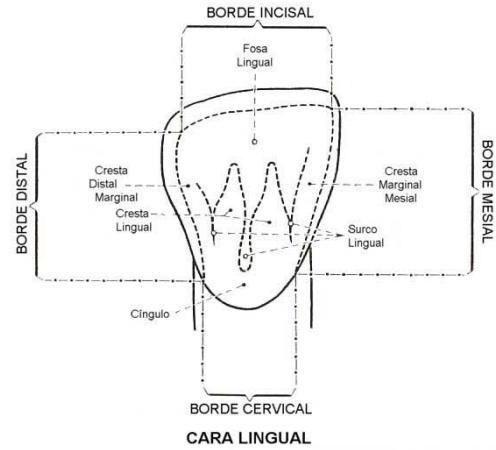

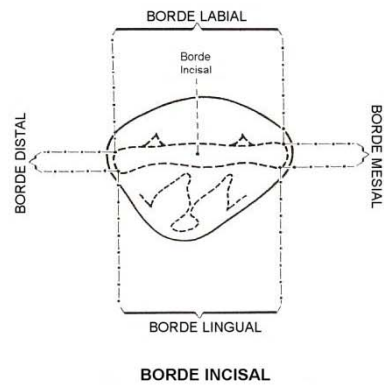

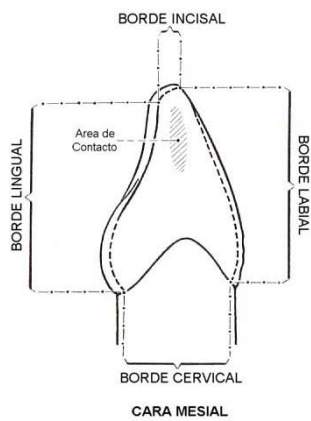

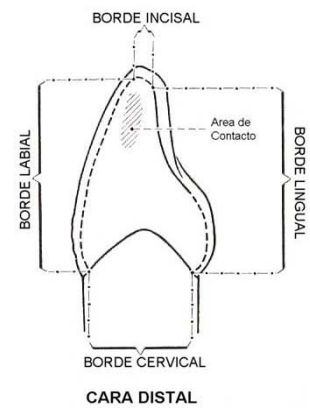

INCISIVO CENTRAL SUPERIOR DERECHO PERMANENTE



VISTA LABIAL



VISTA LINGUAL



VISTA MESIAL



VISTA DISTAL

INCISIVO CENTRAL SUPERIOR DERECHO PERMANENTE

BOSQUEJO GRAFICO DE LOS CINCO TIPOS DE CARAS LINGUALES



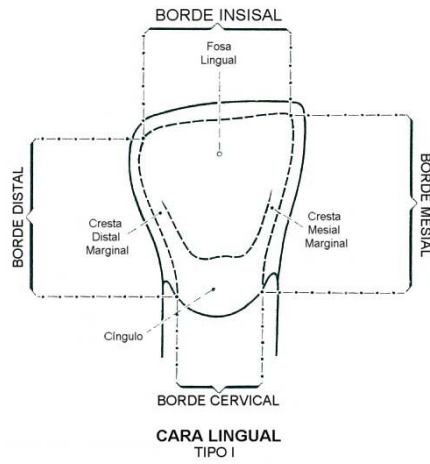

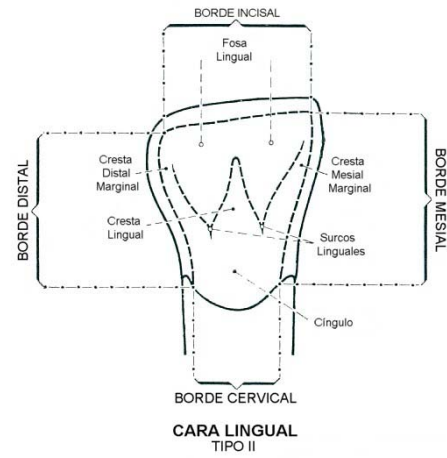

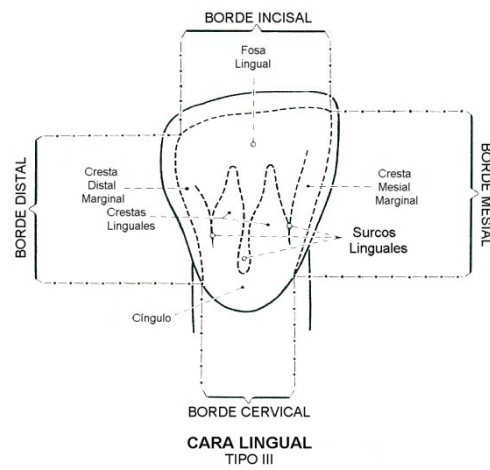

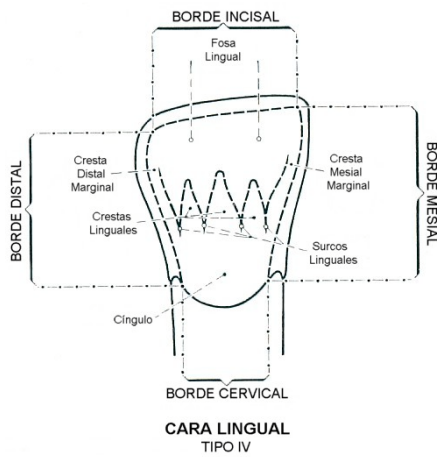

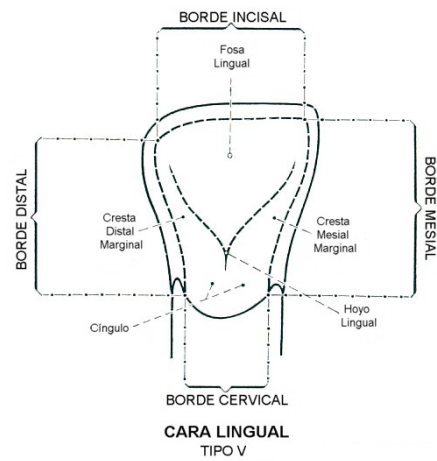

INCISIVO CENTRAL SUPERIOR DERECHO PERMANENTE

ILUSTRANDO LOS CINCO TIPOS DE CARAS LINGUALES



VISTA LINGUAL
TIPO I



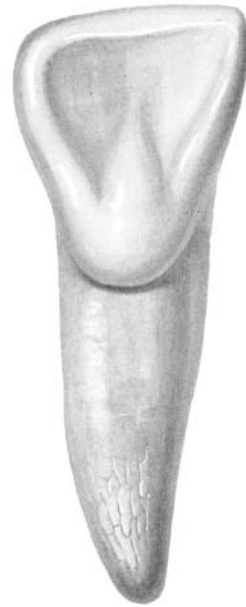

VISTA LINGUAL
TIPO II



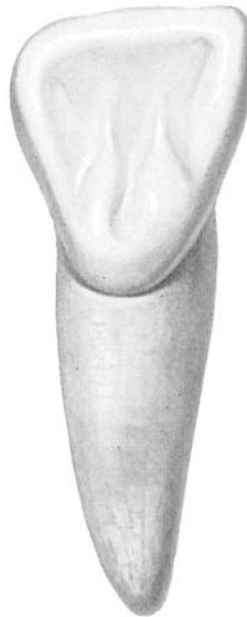

VISTA LINGUAL
TIPO III

VISTA LINGUAL
TIPO IV

VISTA LINGUAL
TIPO V

INCISIVO CENTRAL SUPERIOR DERECHO PERMANENTE



SECCION DISTO-MESIAL
VISTA LINGUAL



SECCION TRANSVERSAL
VISTA INCISAL

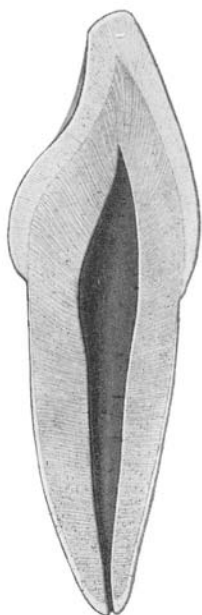

SECCION LINGUO-LABIAL
VISTA MESIAL

**INCISIVO LATERAL SUPERIOR
DERECHO PERMANENTE**

INCISIVO LATERAL SUPERIOR DERECHO PERMANENTE

BOSQUEJO GRAFICO



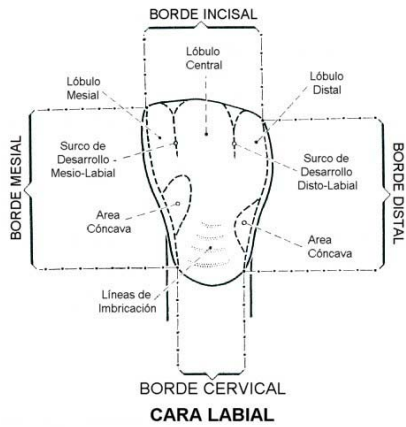

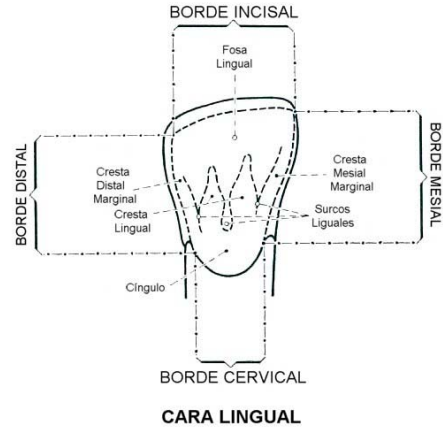

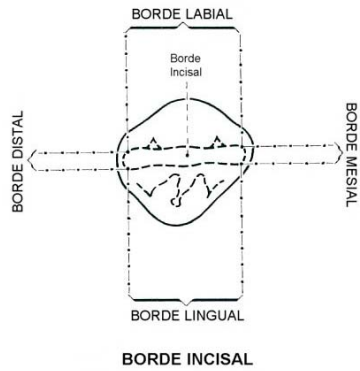

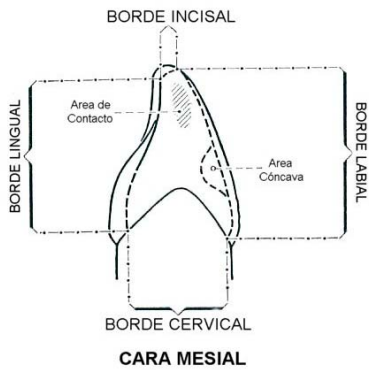

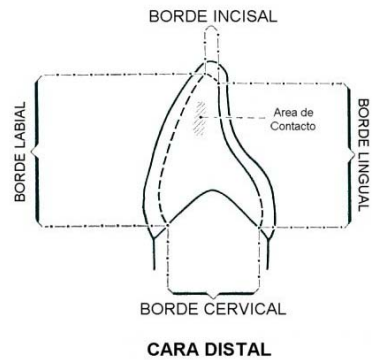

INCISIVO LATERAL SUPERIOR DERECHO PERMANENTE



VISTA LABIAL



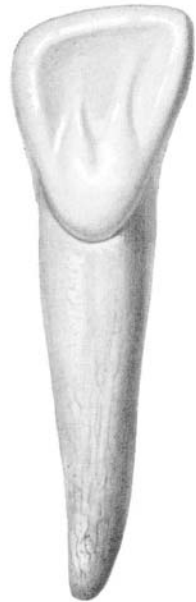

VISTA LINGUAL



VISTA INCISAL



VISTA MESIAL



VISTA DISTAL

INCISIVO LATERAL SUPERIOR DERECHO PERMANENTE

BOSQUEJO GRAFICO DE LOS CINCO TIPOS DE CARAS LINGUALES



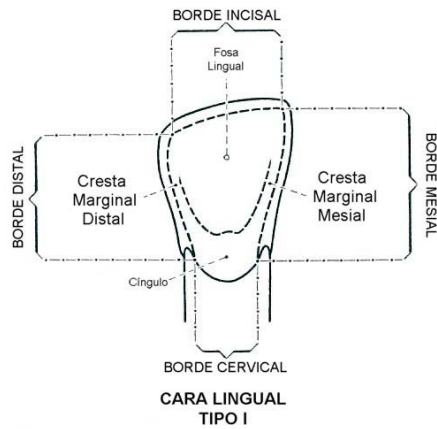

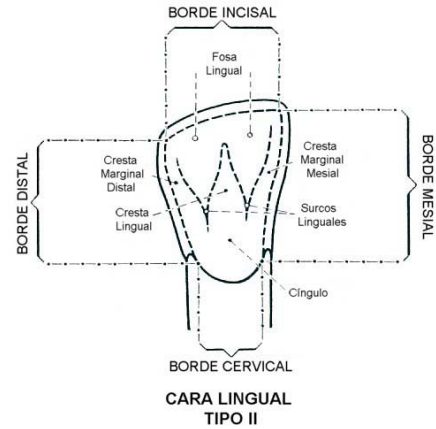

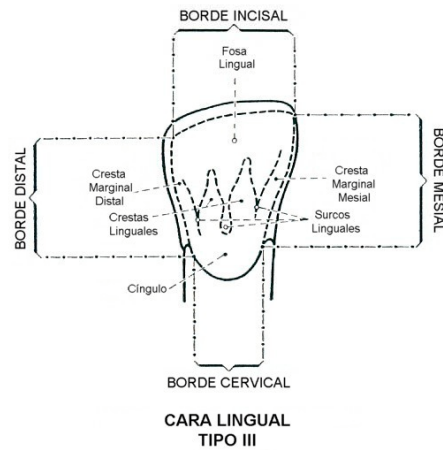

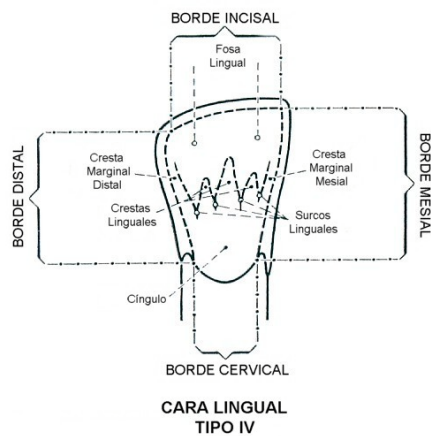

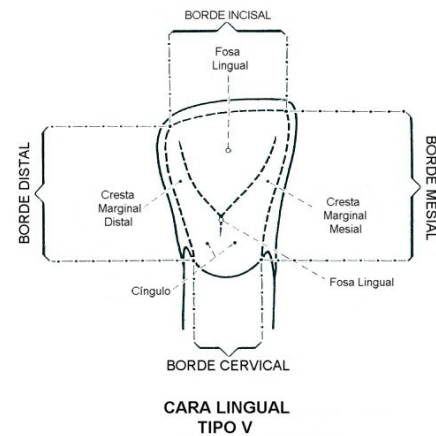

INCISIVO LATERAL SUPERIOR DERECHO PERMANENTE
ILUSTRANDO LOS CINCO TIPOS DE CARAS LINGUALES



VISTA LINGUAL
TIPO I



VISTA LINGUAL
TIPO II



VISTA LINGUAL
TIPO III

VISTA LINGUAL
TIPO IV



VISTA LINGUAL
TIPO V

INCISIVO LATERAL SUPERIOR DERECHO PERMANENTE
CAMARA PULPAR



SECCION DISTO-MESIAL
VISTA LINGUAL



SECCION TRANSVERSAL
VISTA INCISAL



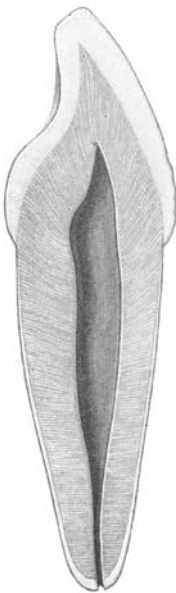

SECCION LINGUO-LABIAL
VISTA MESIAL

**INCISIVO CENTRAL INFERIOR
DERECHO PERMANENTE**

INCISIVO CENTRAL INFERIOR DERECHO PERMANENTE **BOSQUEJO GRAFICO**



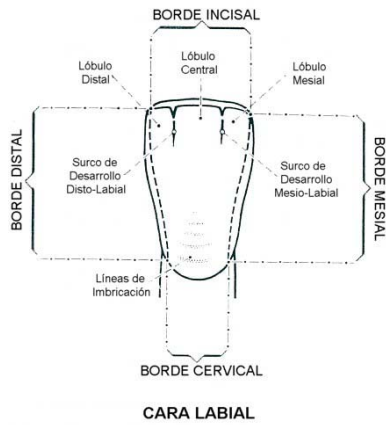

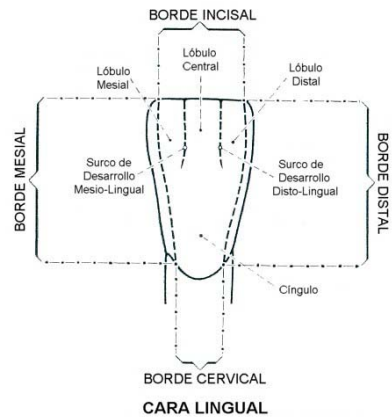

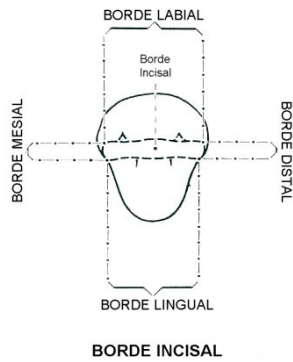

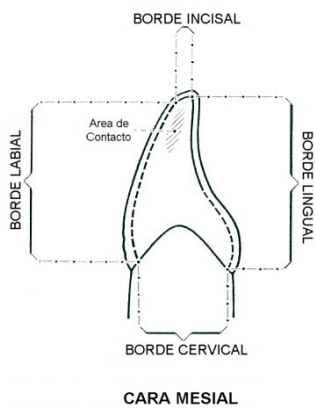

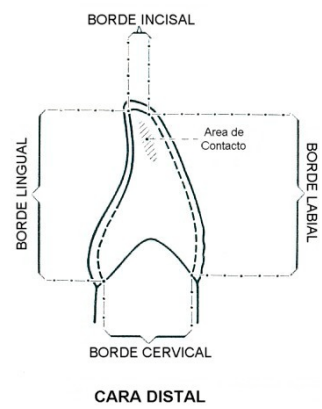

INCISIVO CENTRAL INFERIOR DERECHO PERMANENTE



VISTA LABIAL



VISTA LINGUAL



VISTA INCISAL

VISTA MESIAL



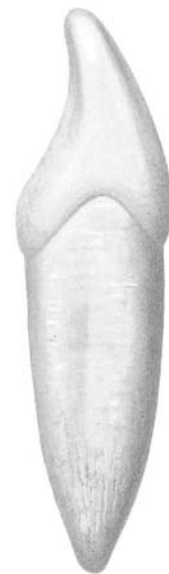

VISTA DISTAL

INCISIVO CENTRAL INFERIOR DERECHO PERMANENTE
CAMARA PULPAR



SECCION MESIO-DISTAL
VISTA LINGUAL



SECCION TRANSVERSAL
VISTA INCISAL

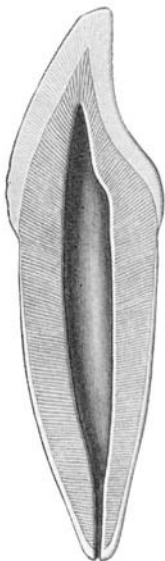

SECCION LABIO-LINGUAL
VISTA MESIAL

**INCISIVO LATERAL INFERIOR
DERECHO PERMANENTE**

INCISIVO LATERAL INFERIOR DERECHO PERMANENTE

BOSQUEJO GRAFICO



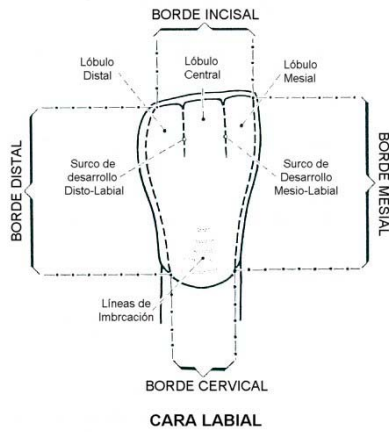

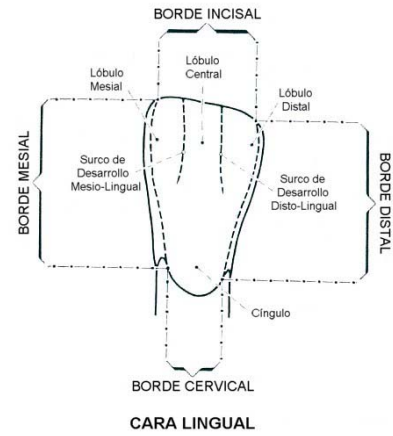

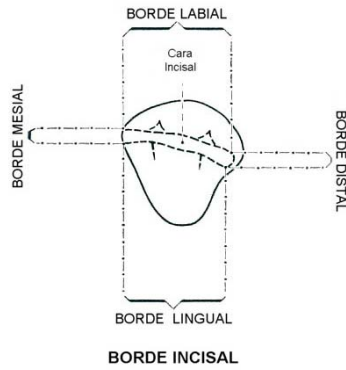

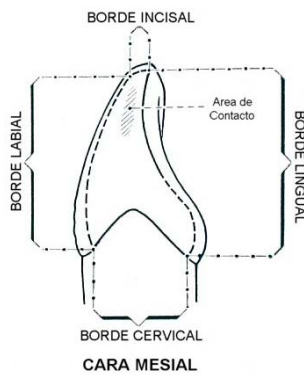

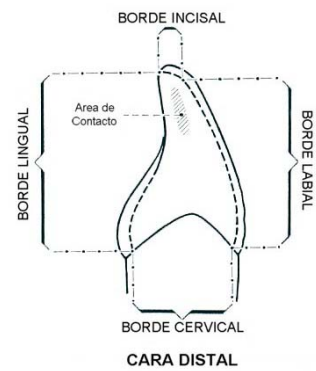

INCISIVO LATERAL INFERIOR DERECHO PERMANENTE



VISTA LABIAL



VISTA LINGUAL



VISTA INCISAL



VISTA MESIAL



VISTA DISTAL

INCISIVO LATERAL INFERIOR DERECHO PERMANENTE
CAMARA PULPAR



SECCION MESIO-DISTAL
VISTA LINGUAL



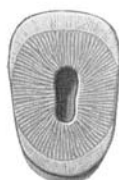

SECCION TRANSVERSAL
VISTA INCISAL



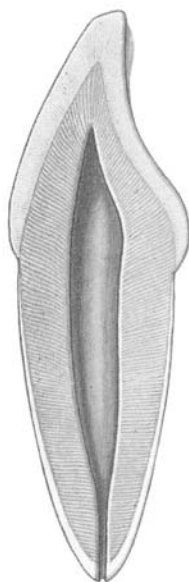

SECCION LABIO-LINGUAL
VISTA MESIAL

II

CANINOS PERMANENTES

**CANINO SUPERIOR DERECHO
PERMANENTE**

CANINO SUPERIOR DERECHO PERMANENTE

BOSQUEJO GRAFICO



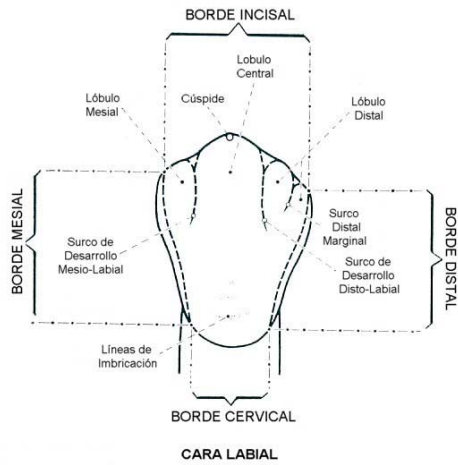

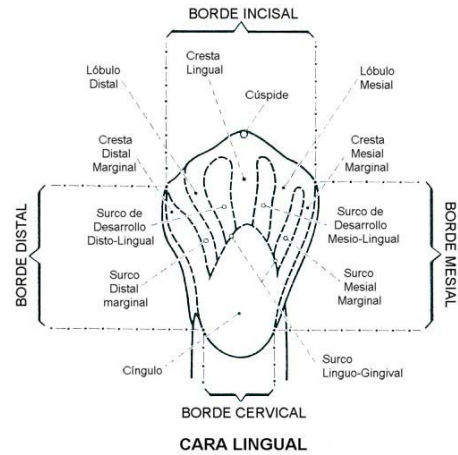

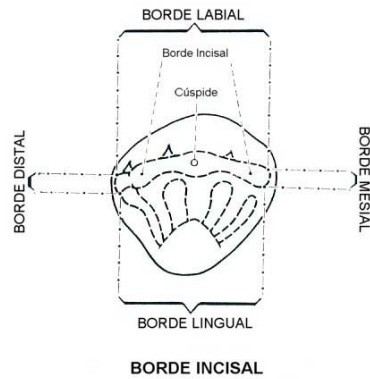

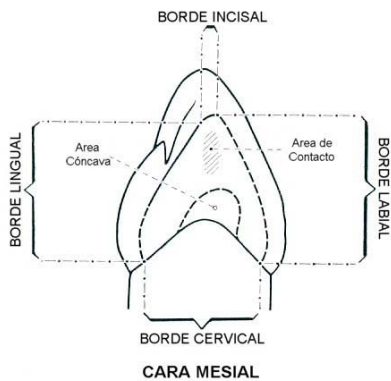

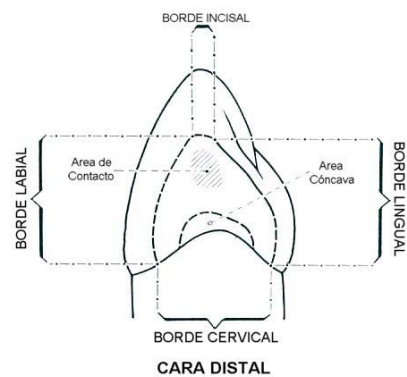

CANINO SUPERIOR DERECHO PERMANENTE



VISTA LABIAL



VISTA LINGUAL



VISTA INCISAL



VISTA MESIAL



VISTA DISTAL

CANINO SUPERIOR DERECHO PERMANENTE

CAMARA PULPAR



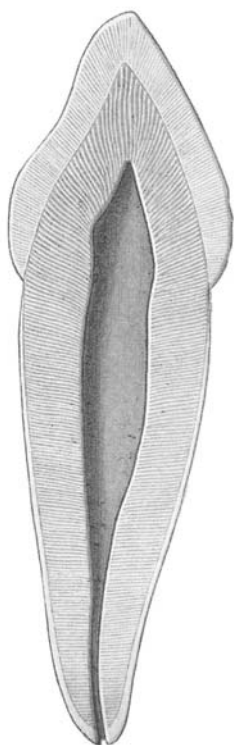

SECCION LINGUO-LABIAL
VISTA MESIAL



SECCION TRANSVERSAL
VISTA INCISAL

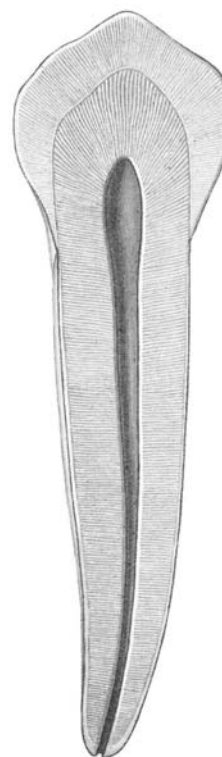

SECCION DISTO-MESIAL
VISTA LINGUAL

**CANINO INFERIOR DERECHO
PERMANENTE**

CANINO INFERIOR DERECHO PERMANENTE

BOSQUEJO GRAFICO



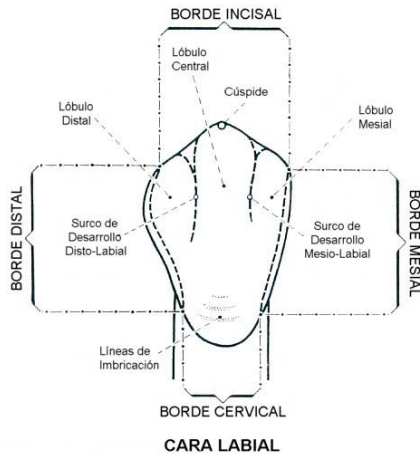

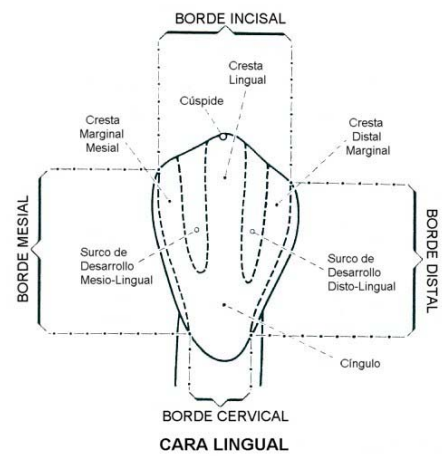

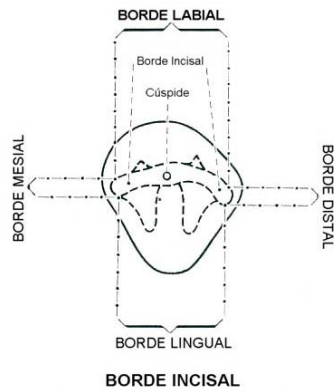

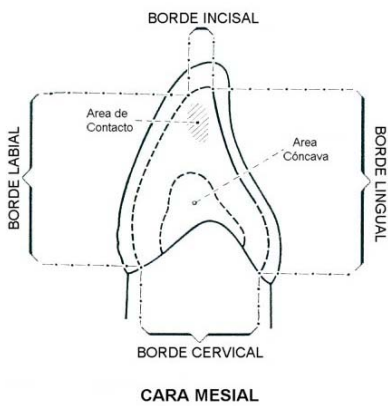

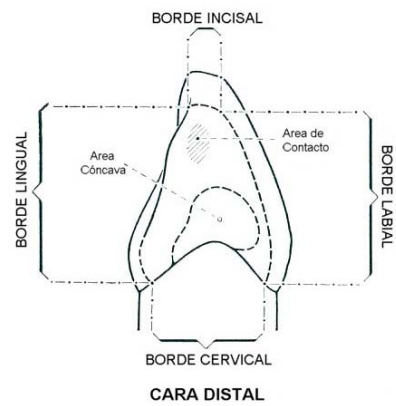

CANINO INFERIOR DERECHO PERMANENTE



VISTA LABIAL



VISTA LINGUAL



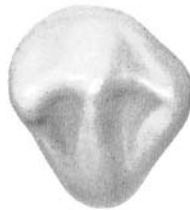

VISTA INCISAL

VISTA MESIAL

VISTA DISTAL

CANINO INFERIOR DERECHO PERMANENTE
CAMARA PULPAR



SECCION MESIO-DISTAL
VISTA LINGUAL



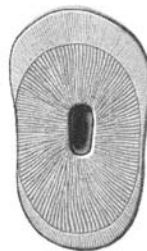

SECCION TRANSVERSAL
VISTA INCISAL



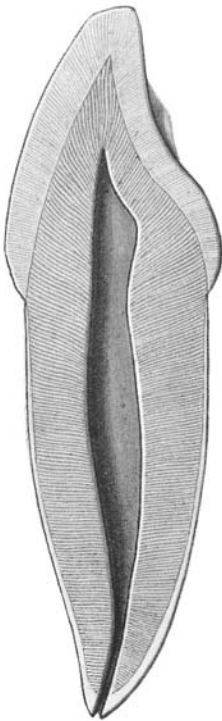

SECCION LABIO-LINGUAL
VISTA MESIAL

III

PREMOLARES

**PRIMER PREMOLAR SUPERIOR
DERECHO PERMANENTE**

PRIMER PREMOLAR SUPERIOR DERECHO BOSQUEJO GRAFICO



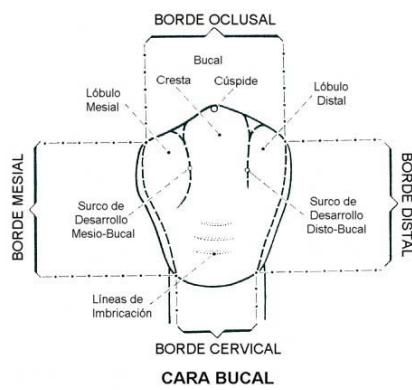

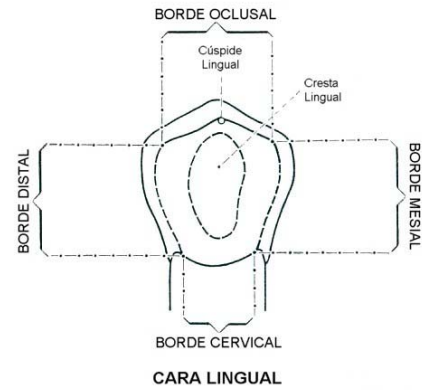

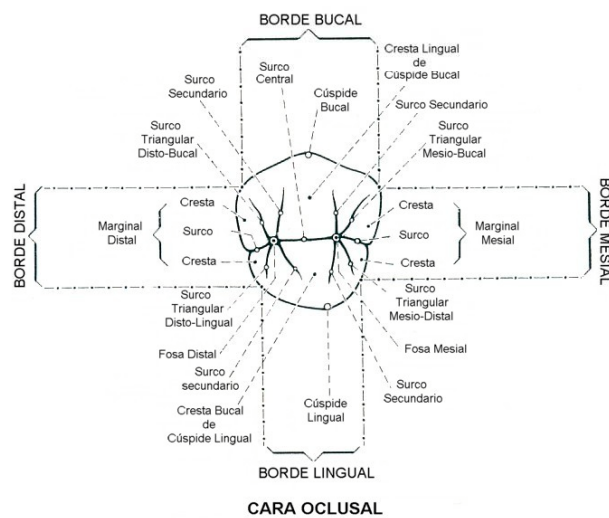

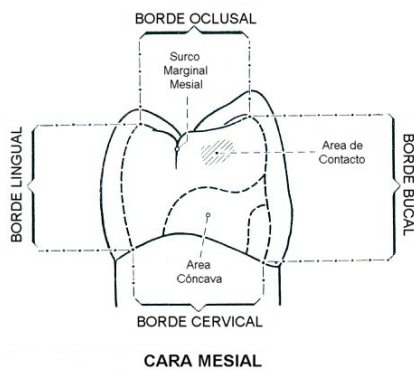

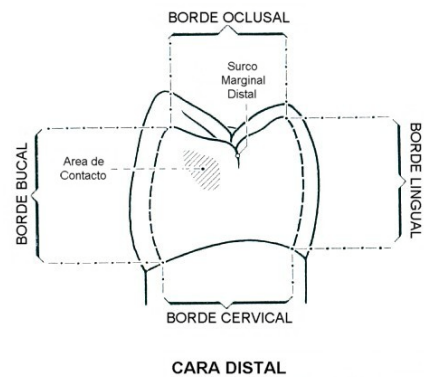

PRIMER PREMOLAR SUPERIOR DERECHO



VISTA BUCAL



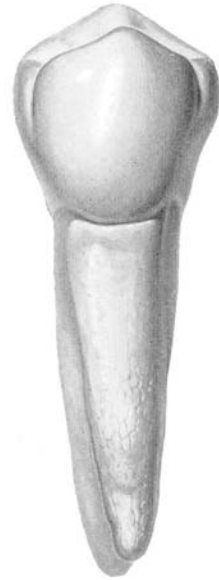

VISTA LINGUAL



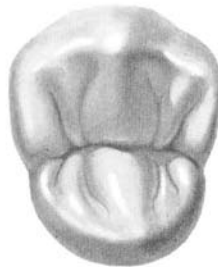

VISTA OCLUSAL



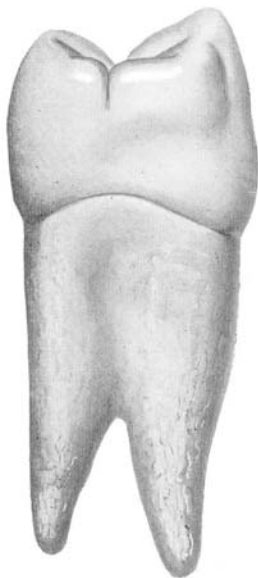

VISTA MESIAL



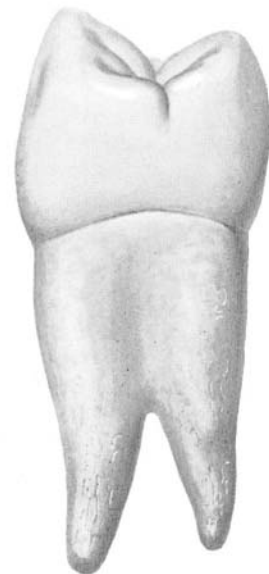

VISTA DISTAL

PRIMER PREMOLAR SUPERIOR DERECHO
CAMARA PULPAR



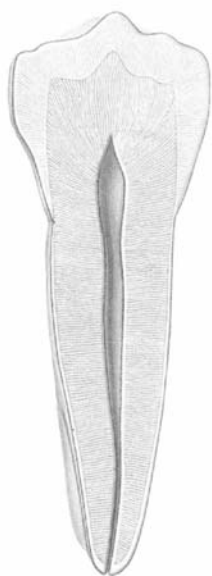

SECCION MESIO-DISTAL
VISTA BUCAL



SECCION DISTO-MESIAL
VISTA LINGUAL



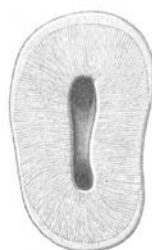

SECCION TRANSVERSAL
VISTA OCLUSAL

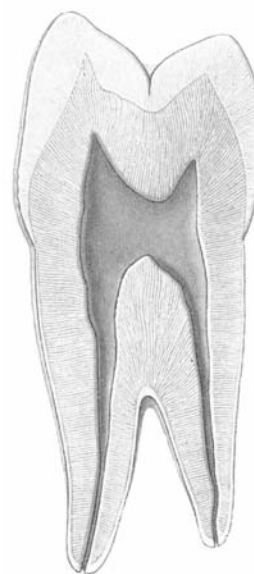

SECCION BUCO-LINGUAL
VISTA DISTAL

**SEGUNDO PREMOLAR SUPERIOR
DERECHO PERMANENTE**

SEGUNDO PREMOLAR SUPERIOR DERECHO

BOSQUEJO GRAFICO



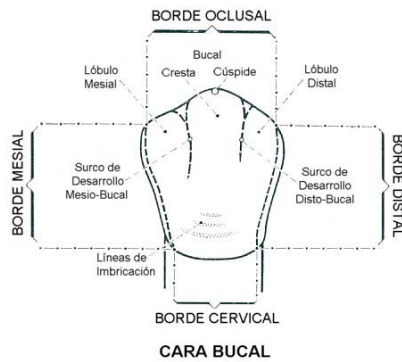

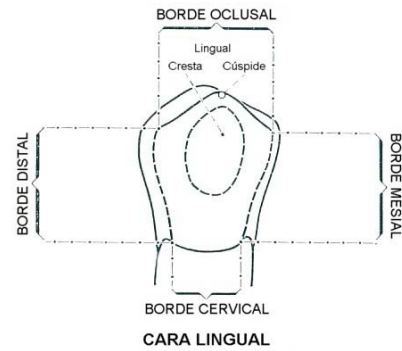

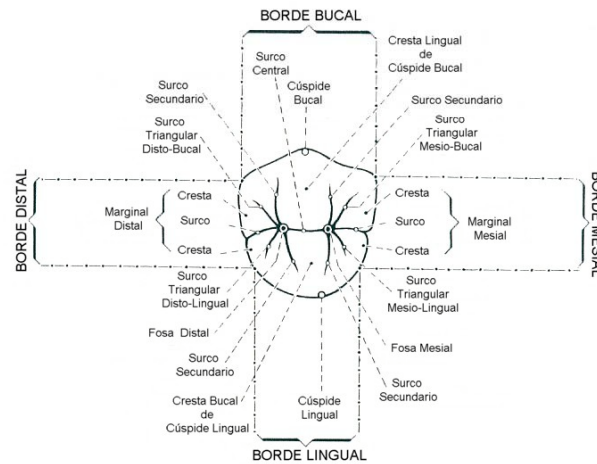

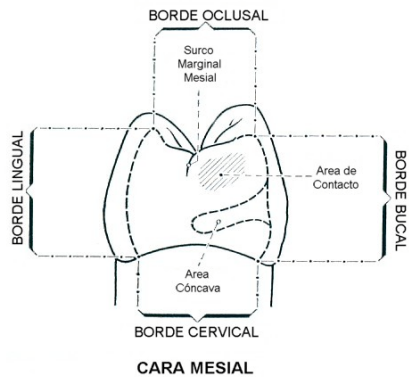

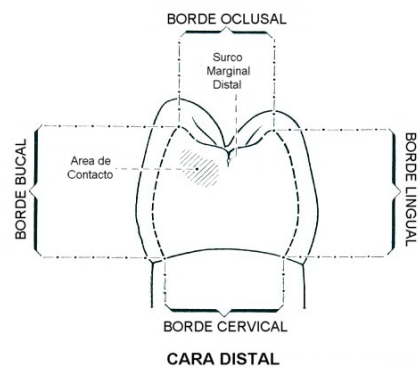

SEGUNDO PREMOLAR SUPERIOR DERECHO



VISTA BUCAL



VISTA LINGUAL



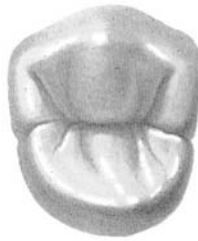

VISTA OCLUSAL

VISTA MESIAL

VISTA DISTAL

SEGUNDO PREMOLAR SUPERIOR DERECHO
CAMARA PULPAR



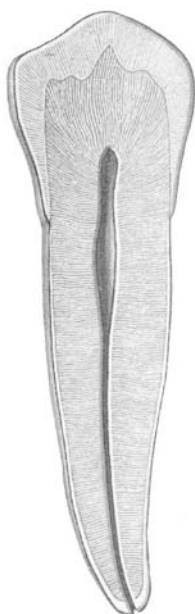

SECCION MESIO-DISTAL
VISTA BUCAL



SECCION DISTO-MESIAL
VISTA LINGUAL



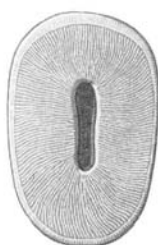

SECCION TRANSVERSAL
VISTA OCLUSAL

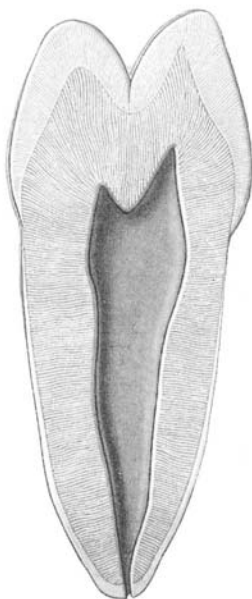

SECCION LINGUO-BUCAL
VISTA MESIAL

**PRIMER PREMOLAR INFERIOR
DERECHO PERMANENTE**

PRIMER PREMOLAR INFERIOR DERECHO

BOSQUEJO GRAFICO



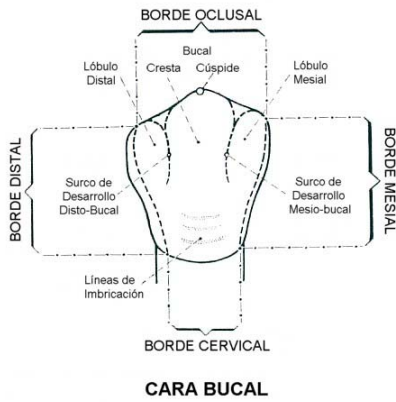

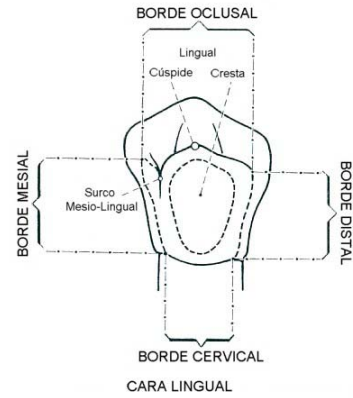

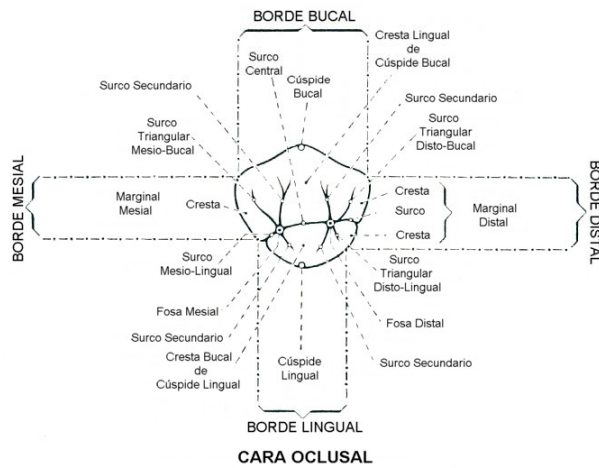

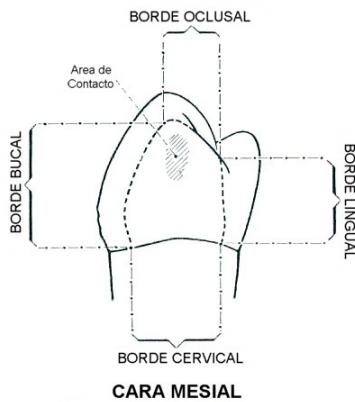

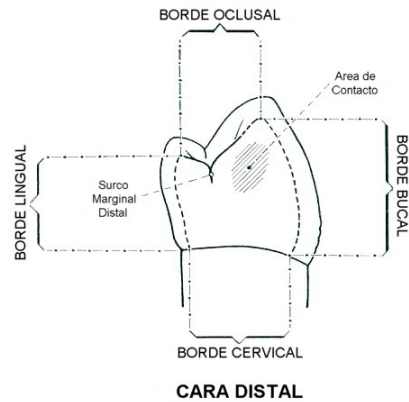

PRIMER PREMOLAR INFERIOR DERECHO



VISTA BUCAL



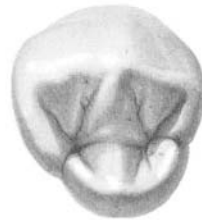

VISTA OCLUSAL



VISTA LINGUAL



VISTA MESIAL



VISTA DISTAL

PRIMER PREMOLAR INFERIOR DERECHO

CAMARA PULPAR



SECCION DISTO-MESIAL
VISTA BUCAL



SECCION MESIO-DISTAL
VISTA LINGUAL



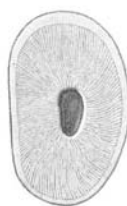

SECCION TRANSVERSAL
VISTA OCLUSAL

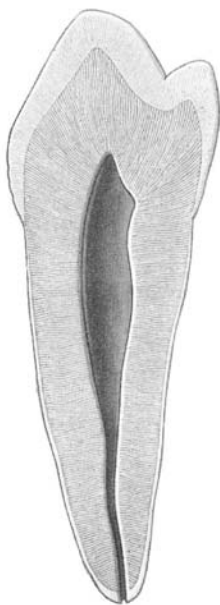

SECCION BUCO-LINGUAL
VISTA MESIAL

**SEGUNDO PREMOLAR INFERIOR
DERECHO PERMANENTE**

SEGUNDO PREMOLAR INFERIOR DERECHO

BOSQUEJO GRAFICO



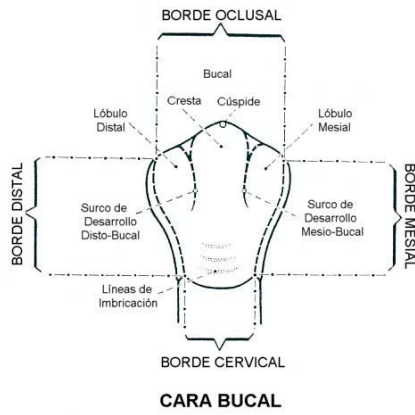

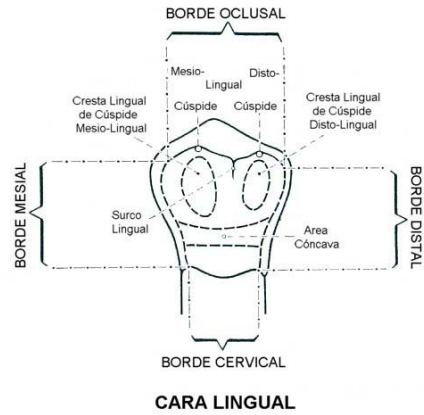

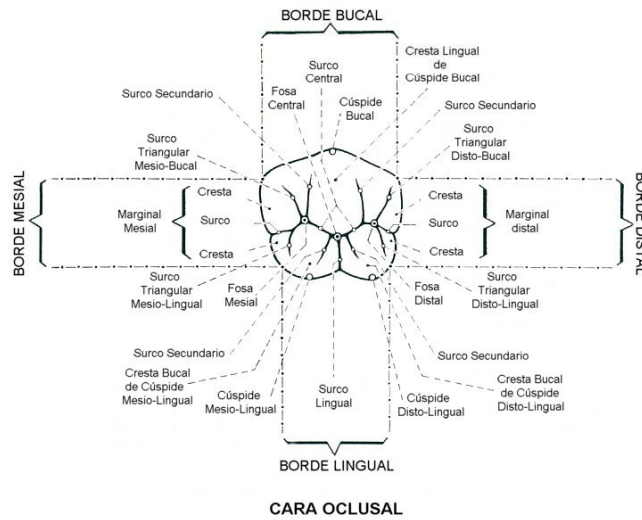

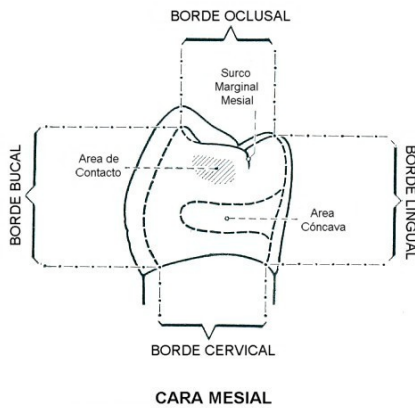

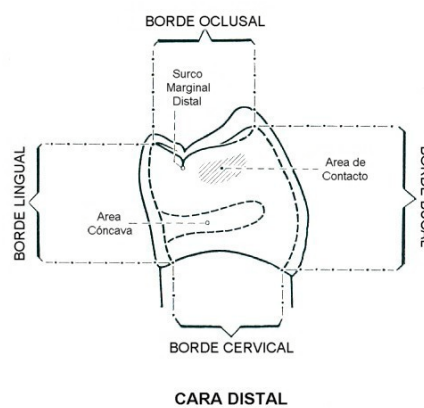

SEGUNDO PREMOLAR INFERIOR DERECHO



VISTA BUCAL



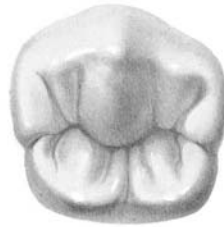

VISTA OCLUSAL



VISTA LINGUAL



VISTA MESIAL



VISTA DISTAL

SEGUNDO PREMOLAR INFERIOR DERECHO

BOSQUEJO GRAFICO ILUSTRANDO LOS TRES TIPOS
DE CARAS OCLUSALES



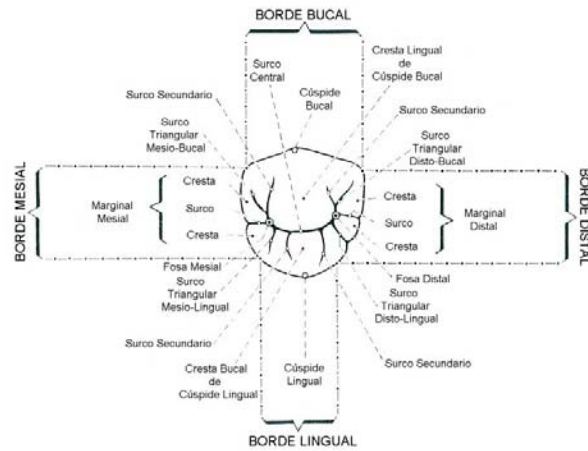

CARA OCLUSAL
TIPO U O CRESCIENTE



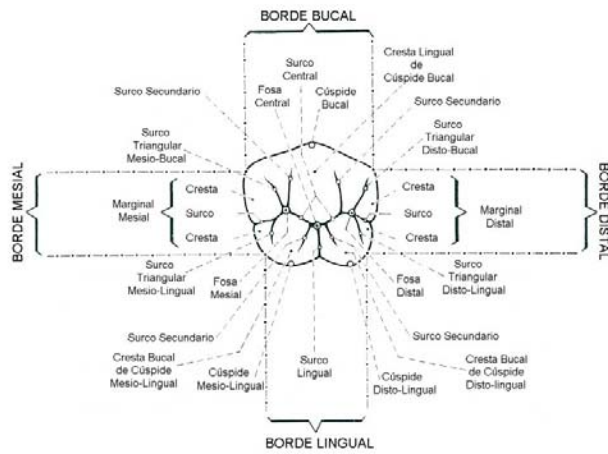

CARA OCLUSAL
TIPO Y



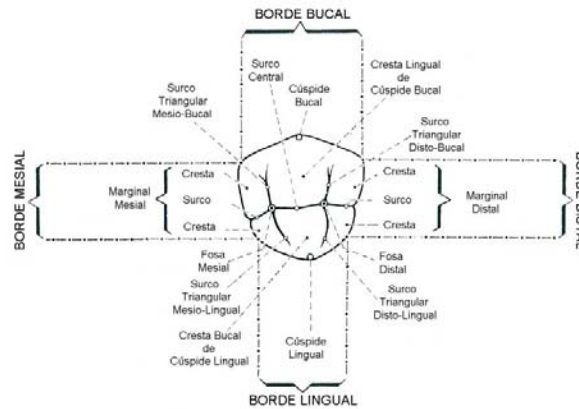

CARA OCLUSAL
TIPO H

SEGUNDO PREMOLAR INFERIOR DERECHO

ILUSTRANDO LOS TRES TIPOS DE VISTAS OCLUSALES



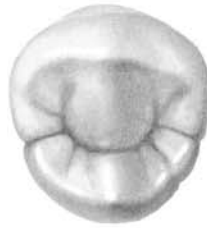

VISTA OCLUSAL
TIPO U O CRECIENTE



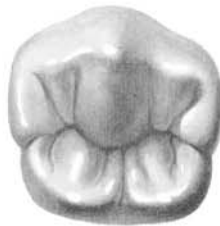

VISTA OCLUSAL
TIPO Y



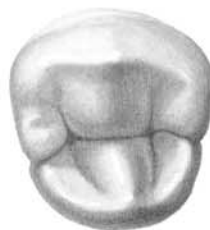

VISTA OCLUSAL
TIPO H

SEGUNDO PREMOLAR INFERIOR DERECHO

CAMARA PULPAR



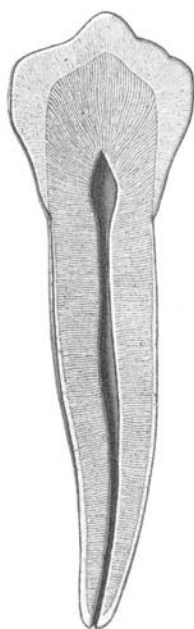

SECCION DISTO-MESIAL
VISTA BUCAL



SECCION MESIO-DISTAL
VISTA LINGUAL



SECCION TRANSVERSAL
CARA OCLUSAL



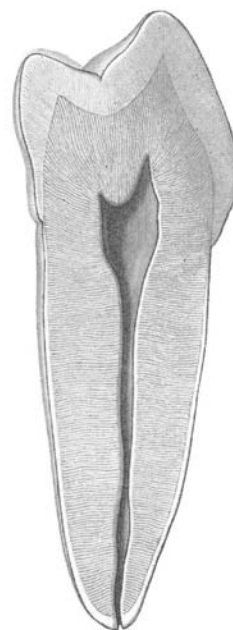

SECCION LINGUO-BUCAL
VISTA DISTAL

IV
MOLARES PERMANENTES

**PRIMER MOLAR SUPERIOR
DERECHO PERMANENTE**

PRIMER MOLAR SUPERIOR DERECHO PERMANENTE

BOSQUEJO GRAFICO



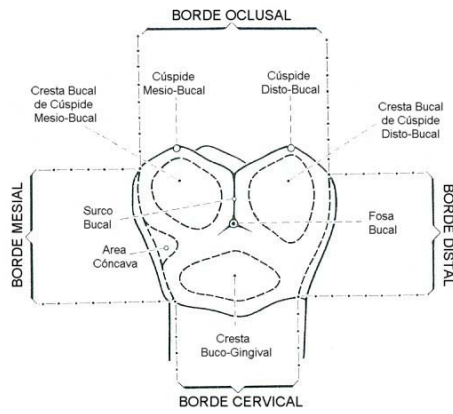

CARA BUCAL



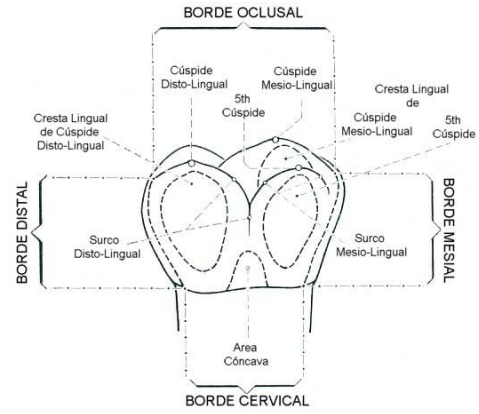

CARA LINGUAL



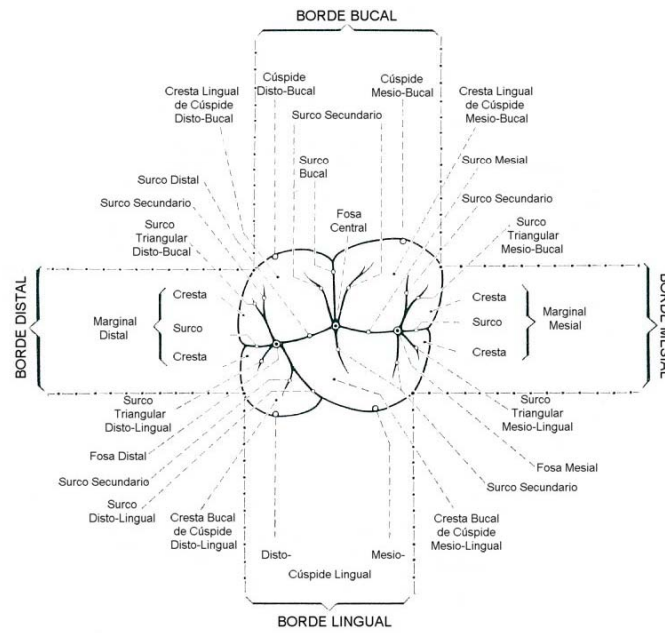

CARA OCLUSAL

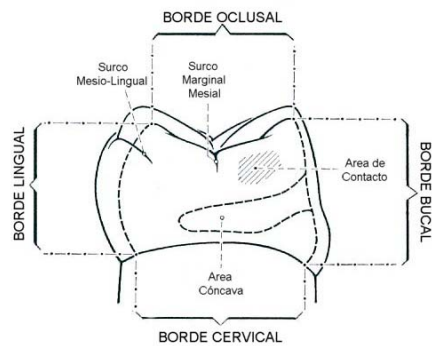

CARA MESIAL



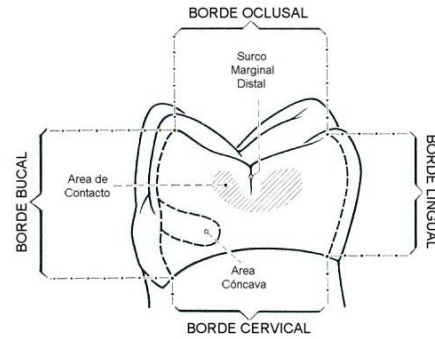

CARA DISTAL

PRIMER MOLAR SUPERIOR DERECHO PERMANENTE



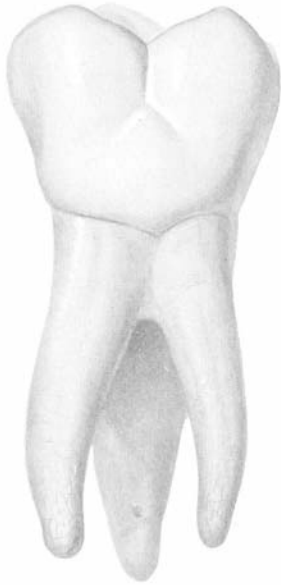

VISTA BUCAL



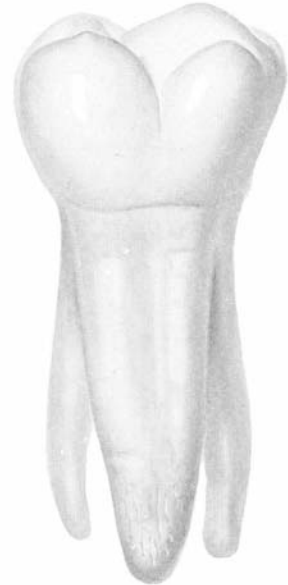

VISTA LINGUAL



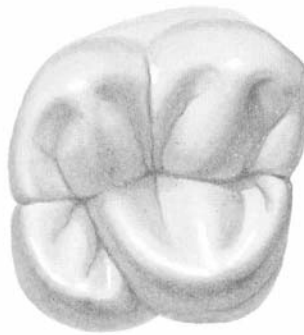

VISTA OCLUSAL



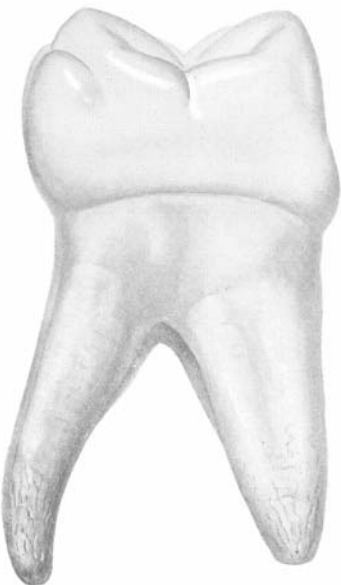

VISTA MESIAL



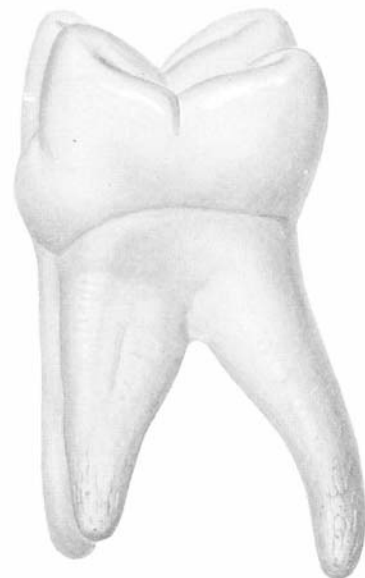

VISTA DISTAL

PRIMER MOLAR SUPERIOR DERECHO PERMANENTE
CAMARA PULPAR



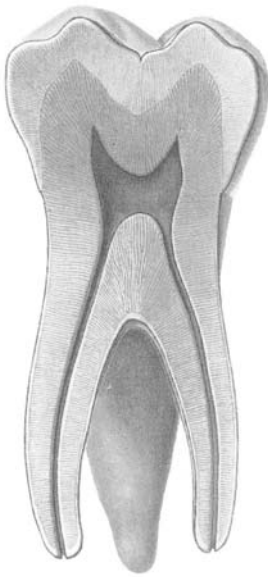

SECCION MESIO-DISTAL
VISTA BUCAL



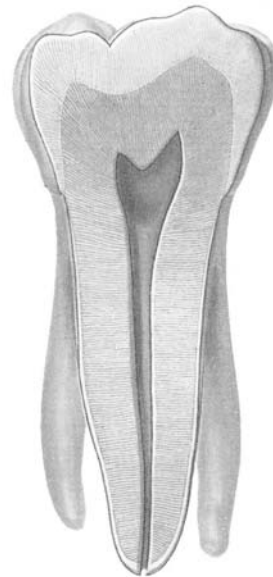

SECCION DISTO-MESIAL
VISTA LINGUAL



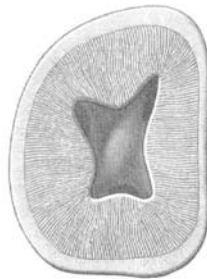

SECCION TRANSVERSAL
VISTA OCLUSAL



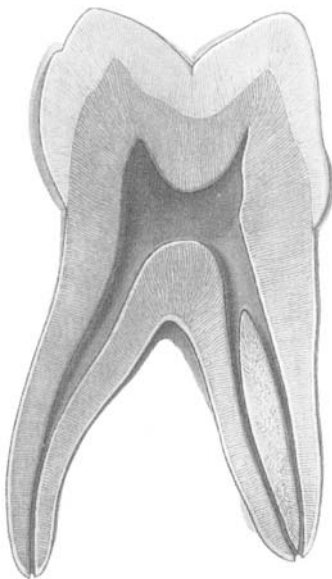

SECCION LINGUO-BUCAL
VISTA MESIAL



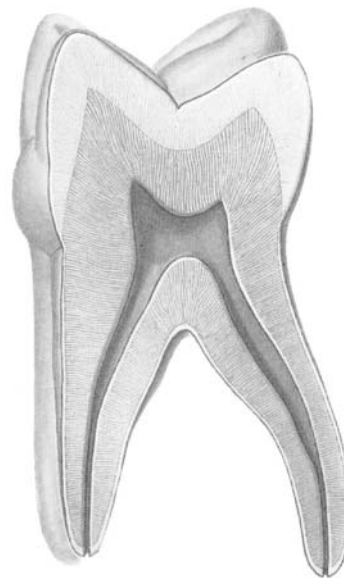

SECCION BUCO-LINGUAL
VISTA DISTAL

**SEGUNDO MOLAR SUPERIOR
DERECHO PERMANENTE**

BOSQUEJO GRAFICO



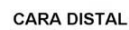

SEGUNDO MOLAR SUPERIOR DERECHO PERMANENTE



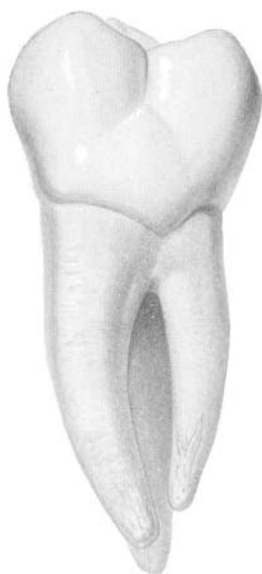

VISTA BUCAL



VISTA LINGUAL



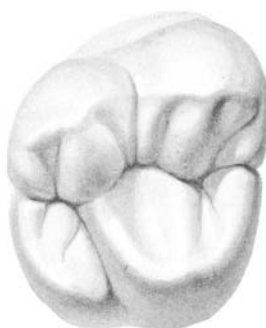

VISTA OCLUSAL

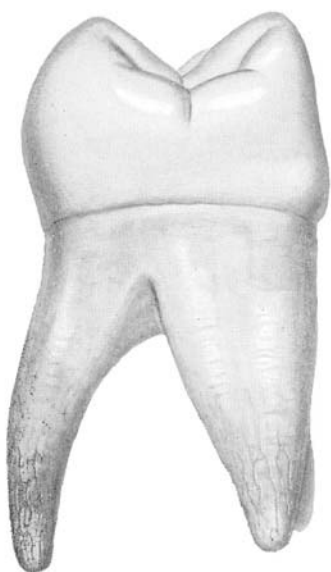

VISTA MESIAL



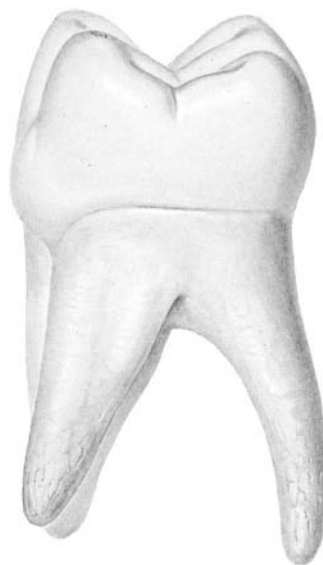

VISTA DISTAL

SEGUNDO MOLAR SUPERIOR DERECHO PERMANENTE
CAMARA PULPAR



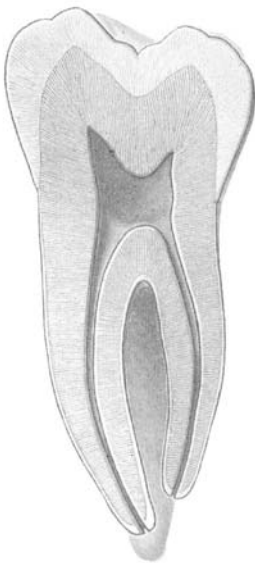

SECCION MESIO-DISTAL
VISTA BUCAL



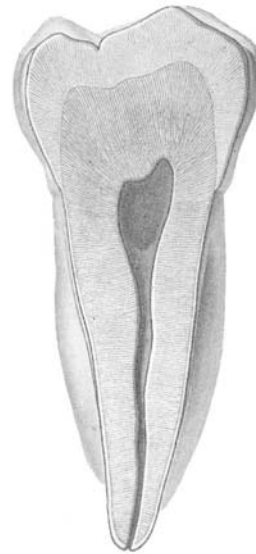

SECCION DISTO-MESIAL
VISTA LINGUAL



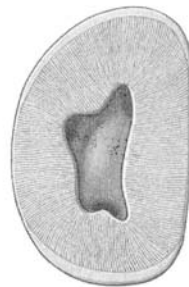

SECCION TRANSVERSAL
VISTA OCLUSAL



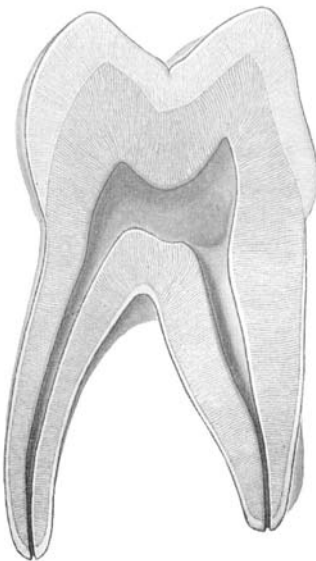

SECCION LINGUO-BUCAL
VISTA MESIAL



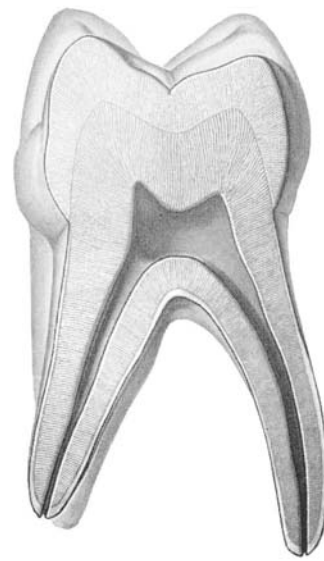

SECCION BUCO-LINGUAL
VISTA DISTAL

**TERCER MOLAR SUPERIOR
DERECHO PERMANENTE**

TERCER MOLAR SUPERIOR DERECHO **TIPO CUATRO-CUSPIDES** BOSQUEJO GRAFICO



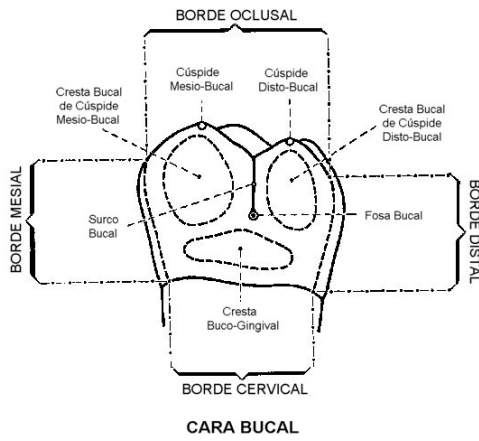

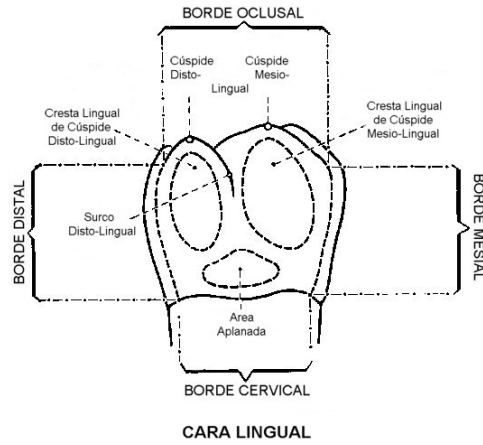

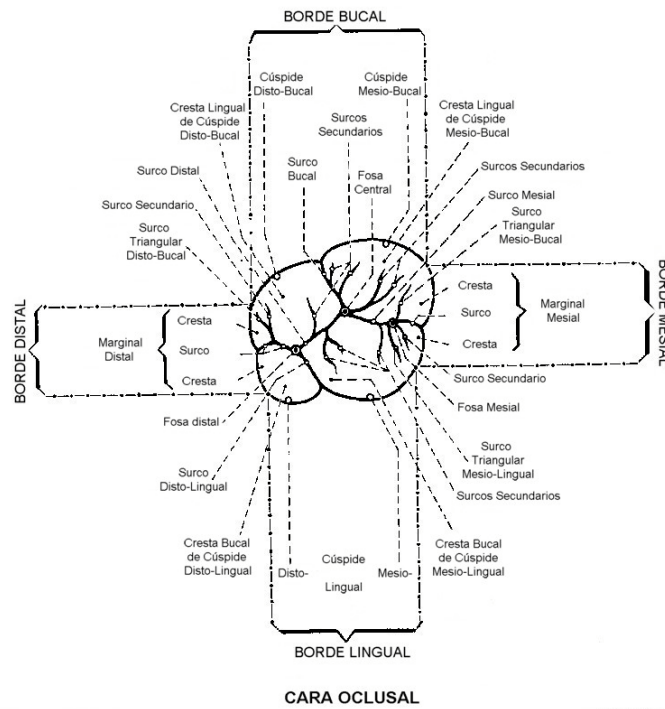

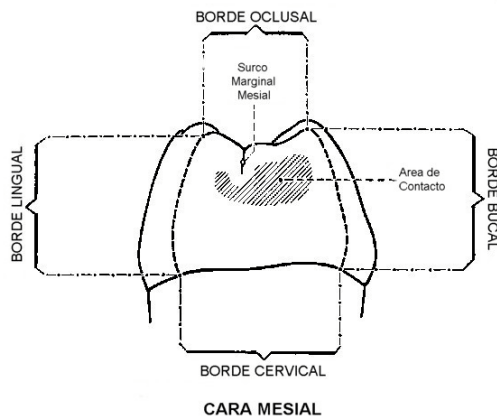

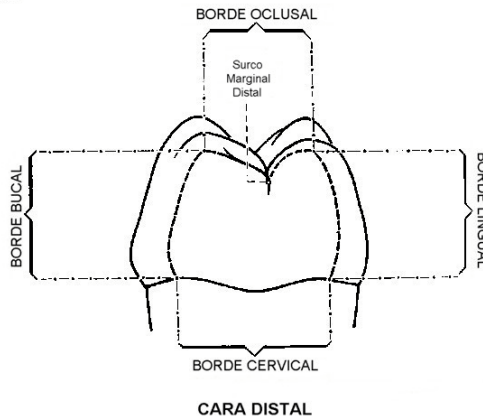

**TERCER MOLAR SUPERIOR DERECHO
TIPO CUATRO - CUSPIDES**



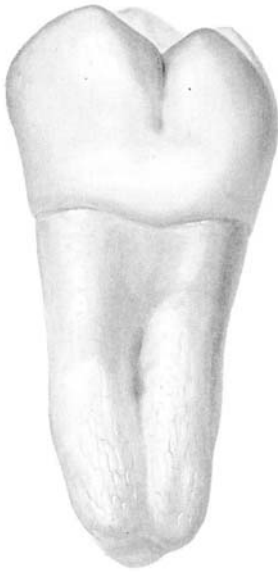

VISTA BUCAL



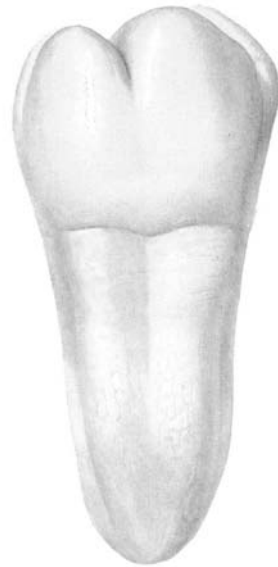

VISTA LINGUAL



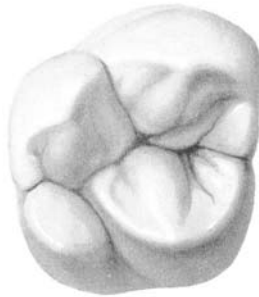

VISTA OCLUSAL

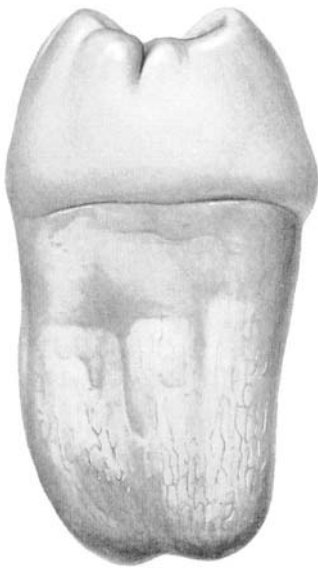

VISTA MESIAL



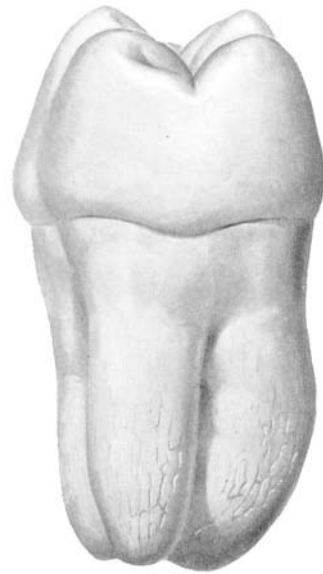

VISTA DISTAL

TERCER MOLAR SUPERIOR DERECHO TIPO TRES-CUSPIDES BOSQUEJO GRAFICO



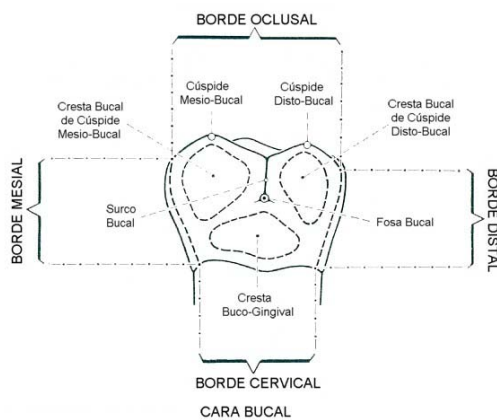

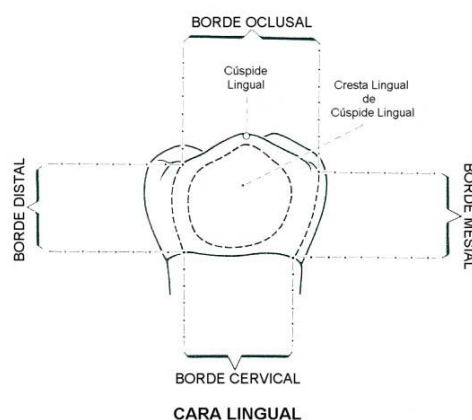

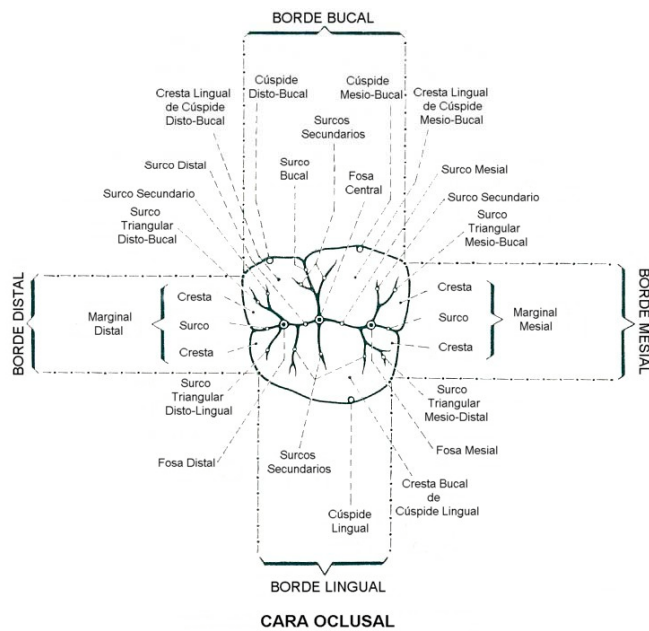

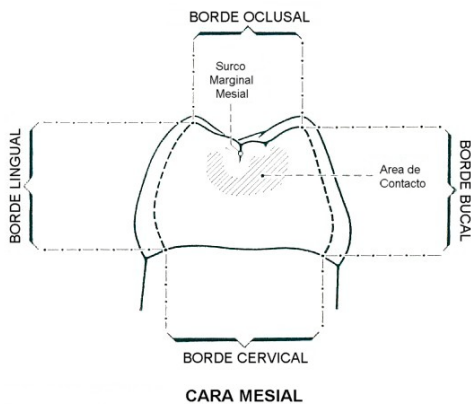

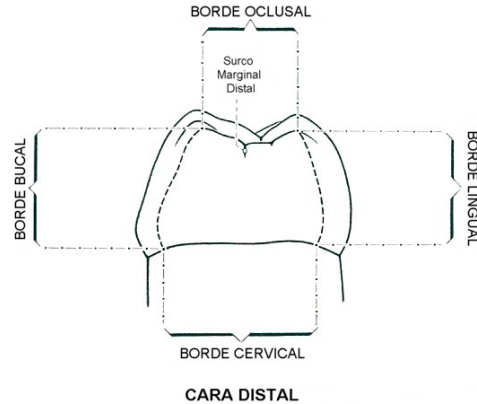

**TERCER MOLAR SUPERIOR DERECHO
TIPO TRES - CUSPIDES**



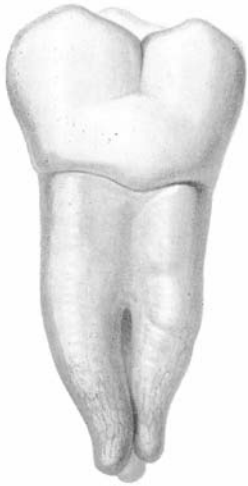

VISTA BUCAL



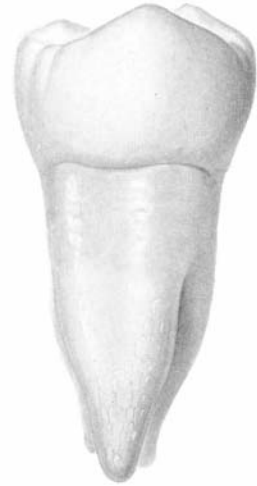

VISTA LINGUAL



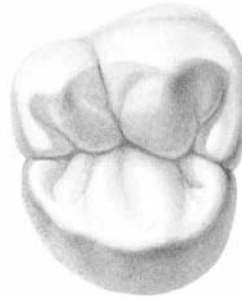

VISTA OCLUSAL

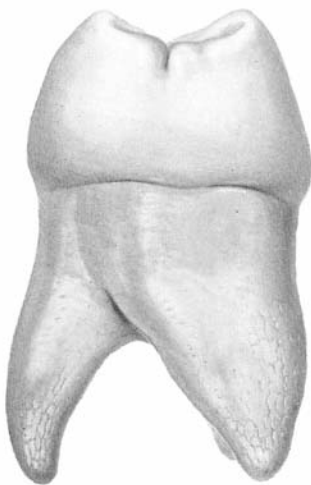

VISTA MESIAL



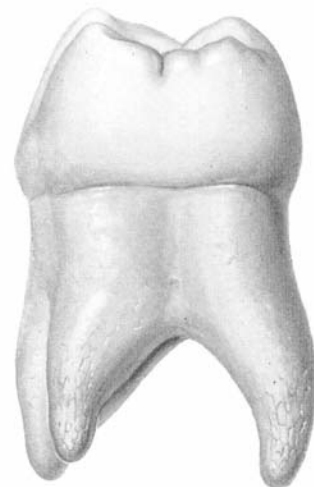

VISTA DISTAL

TERCER MOLAR SUPERIOR DERECHO
TIPO-CUSPIDE CONTINUA
 BOSQUEJO GRAFICO



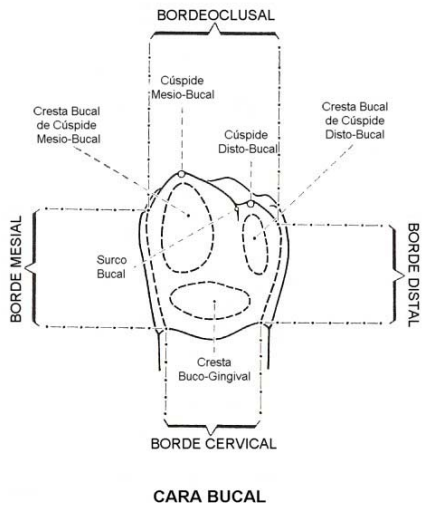

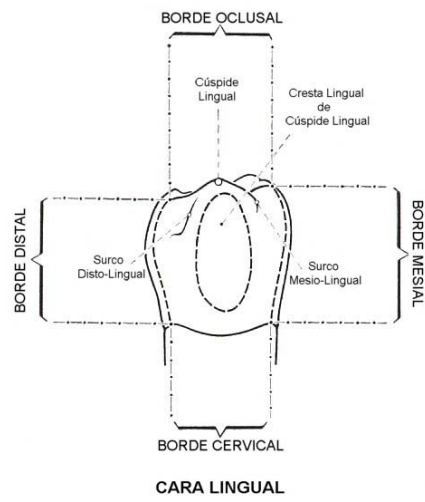

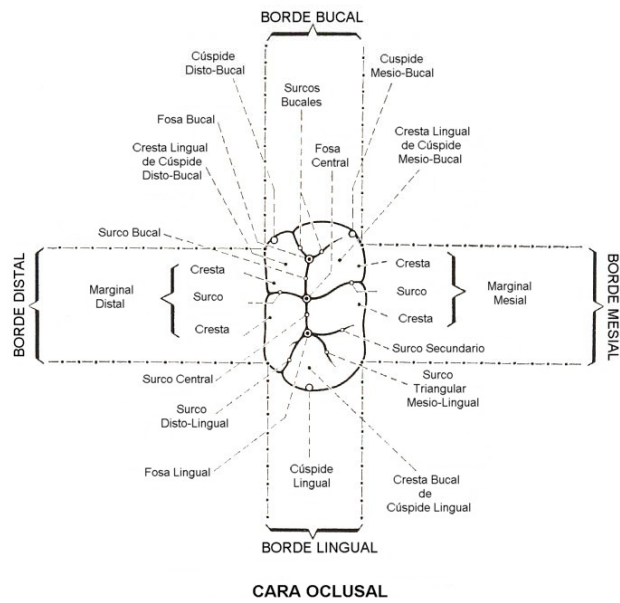

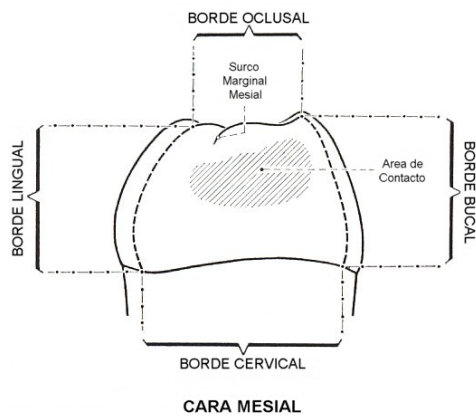

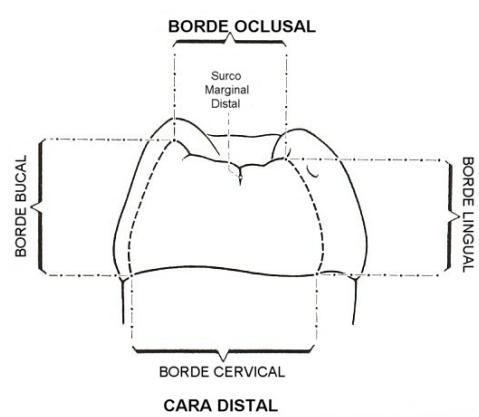

**TERCER MOLAR SUPERIOR DERECHO
TIPO CUSPIDE - CONTINUA**



VISTA BUCAL



VISTA LINGUAL



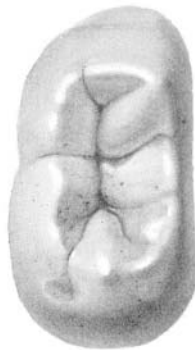

VISTA OCLUSAL

VISTA MESIAL

VISTA DISTAL

TERCER MOLAR SUPERIOR DERECHO
CAMARA PULPAR



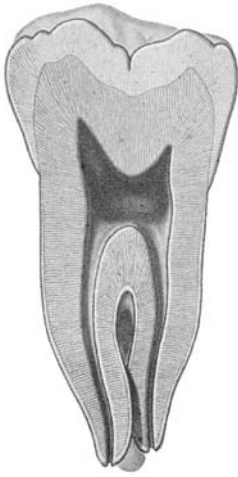

SECCION MESIO-DISTAL
VISTA BUCAL



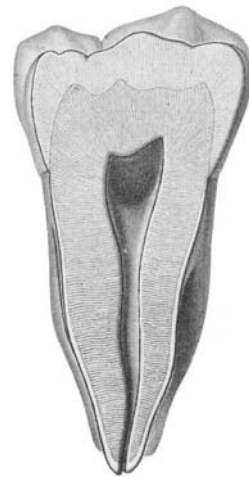

SECCION DISTO-MESIAL
VISTA LINGUAL



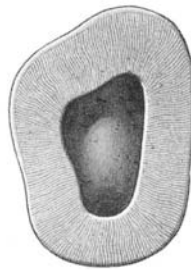

SECCION TRANSVERSAL
VISTA OCLUSAL



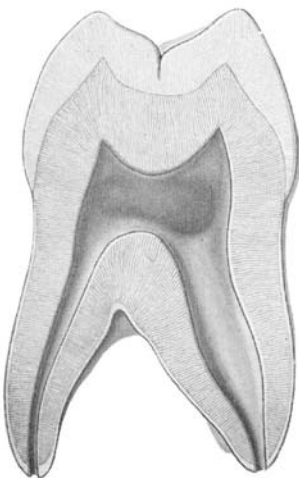

SECCION LINGUO-BUCAL
VISTA MESIAL

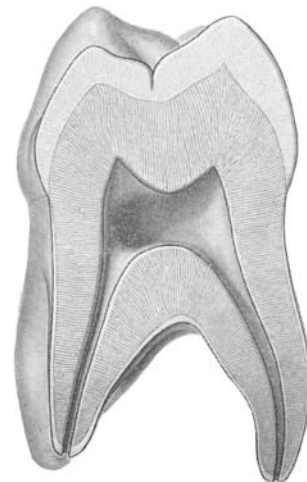

SECCION BUCO-LINGUAL
VISTA DISTAL

**PRIMER MOLAR INFERIOR
DERECHO PERMANENTE**

PRIMER MOLAR INFERIOR DERECHO PERMANENTE

BOSQUEJO GRAFICO



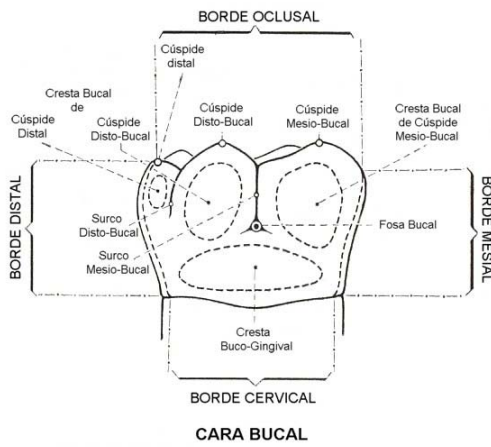

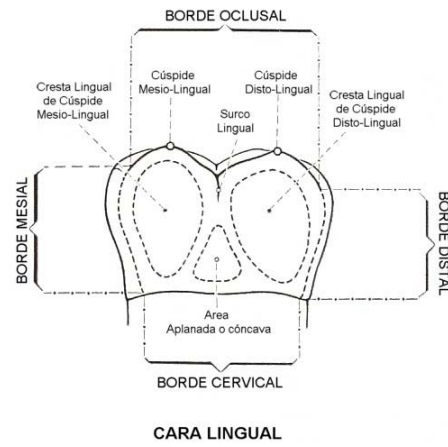

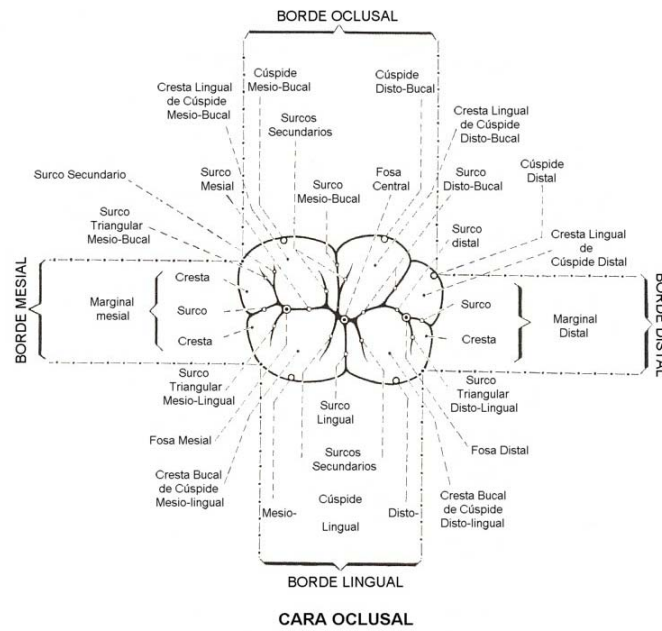

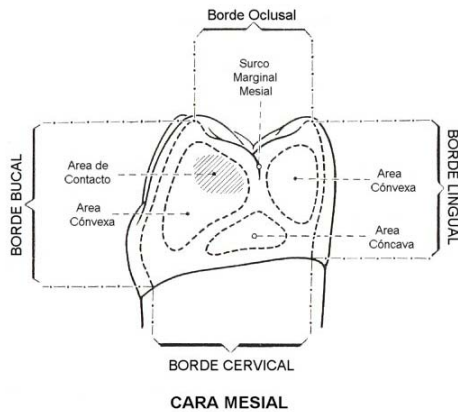

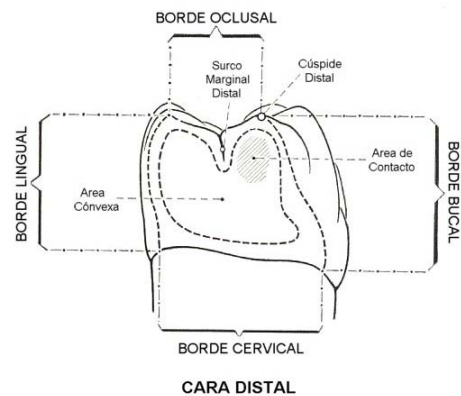

PRIMER MOLAR INFERIOR DERECHO PERMANENTE



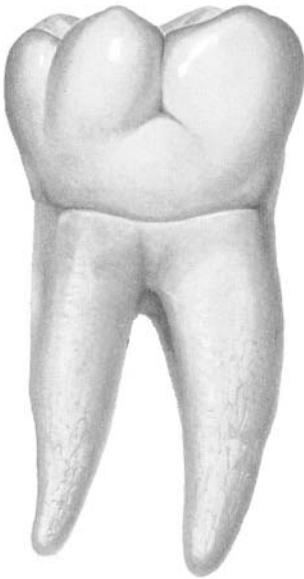

VISTA BUCAL



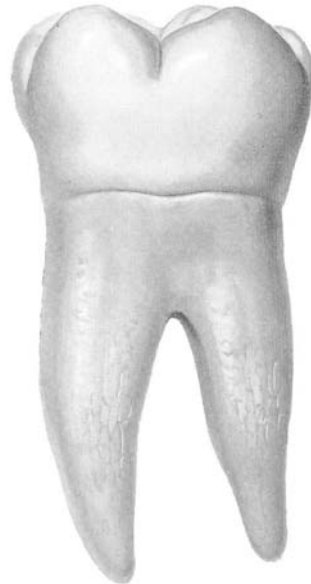

VISTA LINGUAL



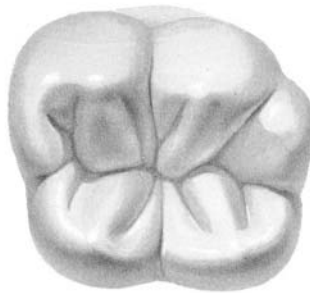

VISTA OCLUSAL

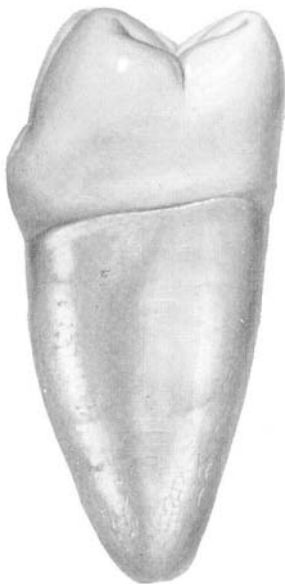

VISTA MESIAL



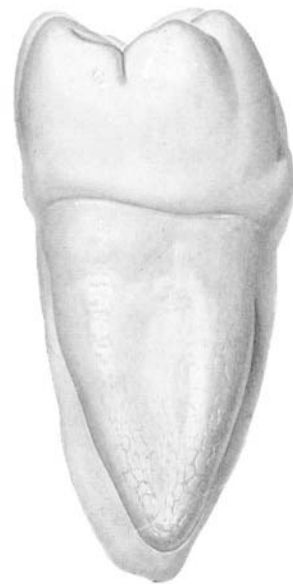

VISTA DISTAL

PRIMER MOLAR INFERIOR DERECHO PERMANENTE



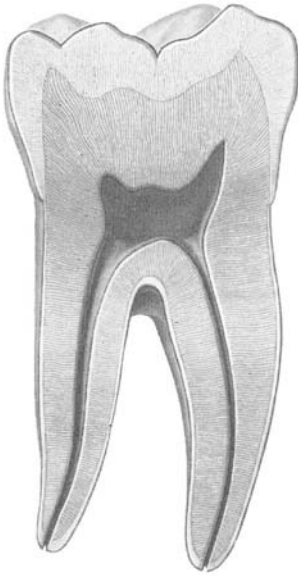

SECCION DISTO-MESIAL
VISTA BUCAL



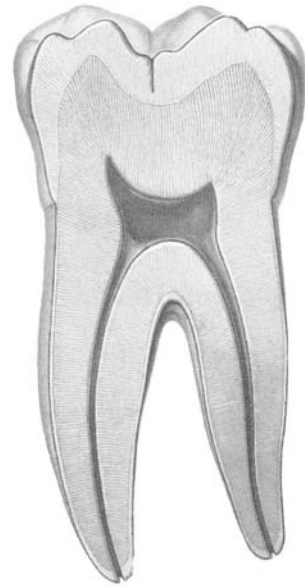

SECCION MESIO-DISTAL
VISTA LINGUAL



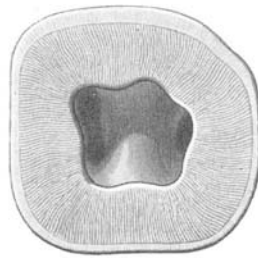

SECCION TRANSVERSAL
VISTA OCLUSAL



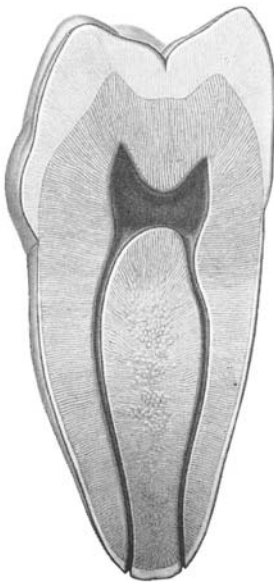

SECCION BUCO-LINGUAL
VISTA MESIAL

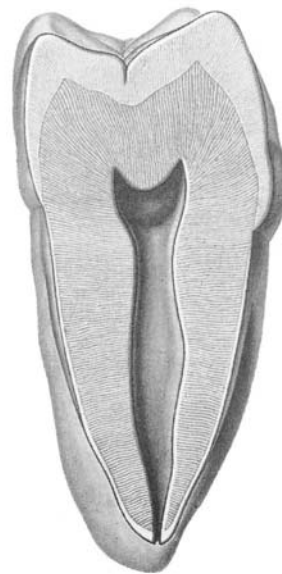

SECCION LINGUO-BUCAL
VISTA DISTAL

**SEGUNDO MOLAR INFERIOR
DERECHO PERMANENTE**

SEGUNDO MOLAR INFERIOR DERECHO PERMANENTE

BOSQUEJO GRAFICO



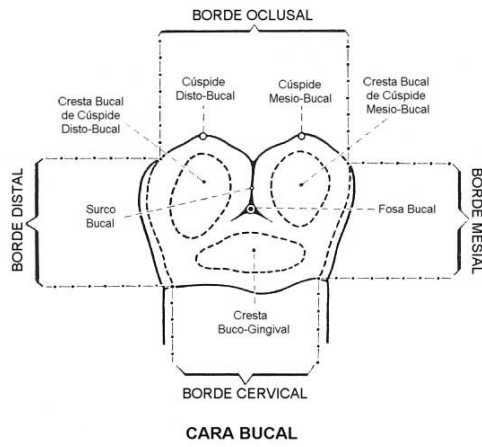

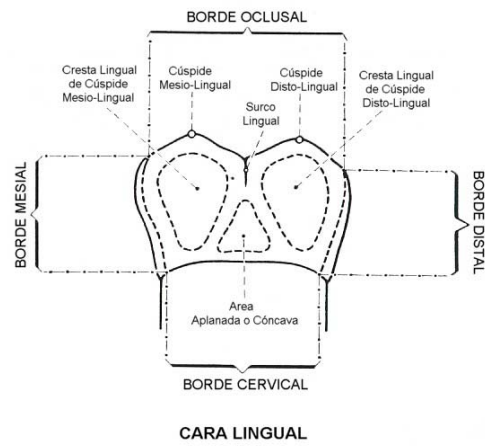

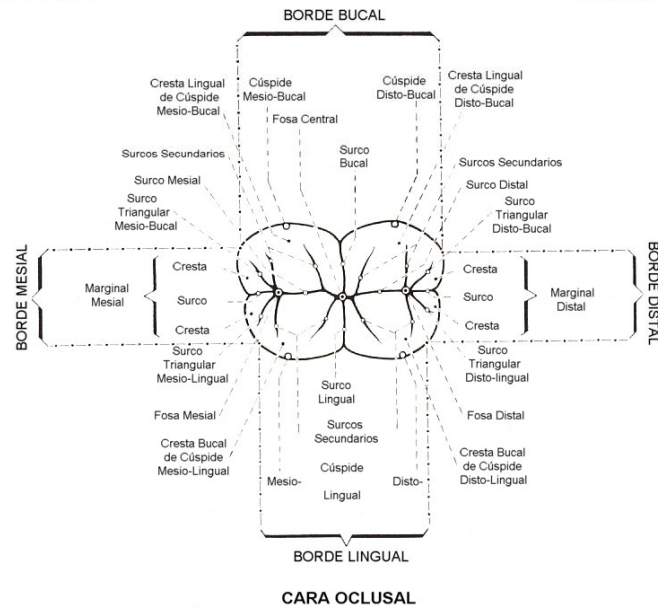

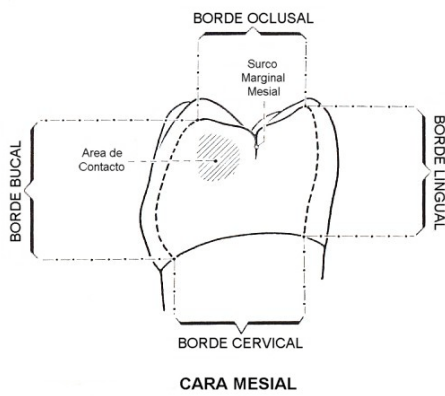

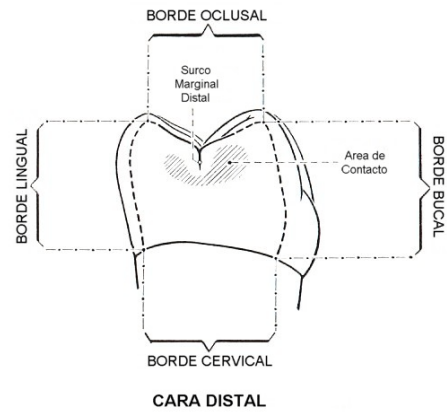

SEGUNDO MOLAR INFERIOR DERECHO PERMANENTE



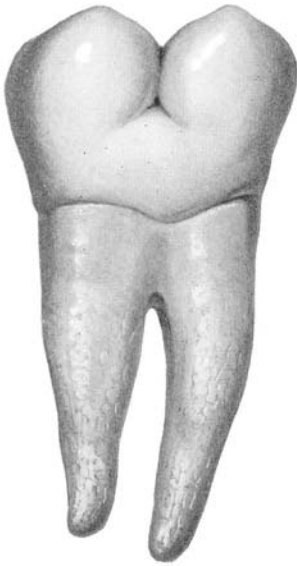

VISTA BUCAL



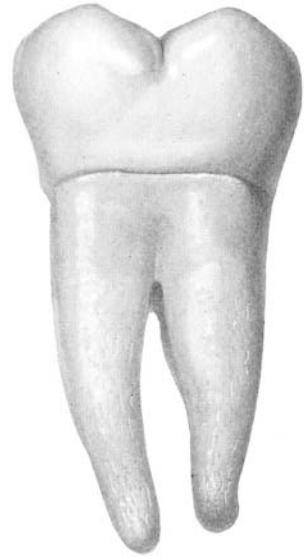

VISTA LINGUAL



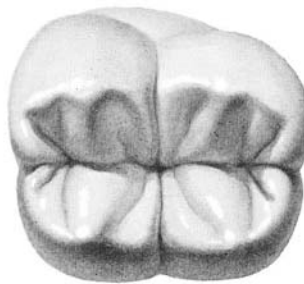

VISTA OCLUSAL

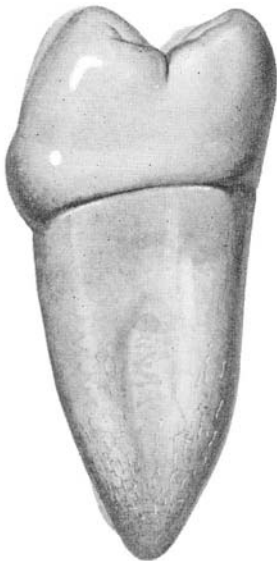

VISTA MESIAL

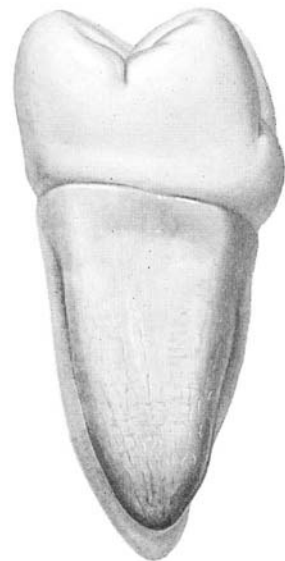

VISTA DISTAL

SEGUNDO MOLAR INFERIOR DERECHO PERMANENTE



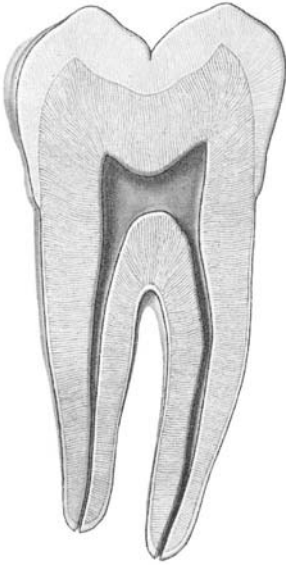

SECCION DISTO-MESIAL
VISTA BUCAL



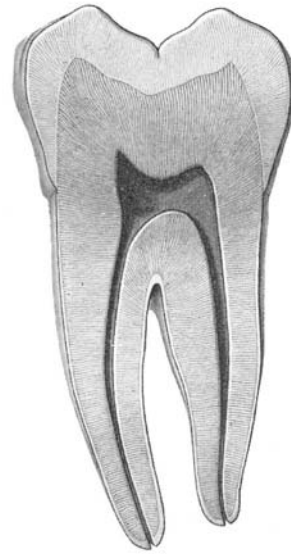

SECCION MESIO-DISTAL
VISTA LINGUAL



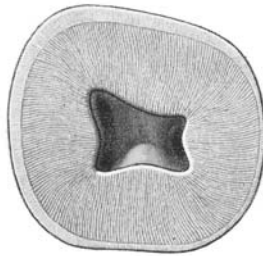

SECCION TRANSVERSAL
VISTA OCLUSAL



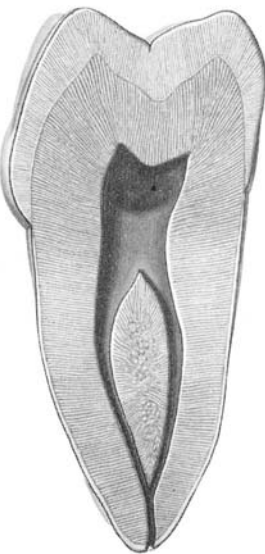

SECCION BUCO-LINGUAL
VISTA MESIAL



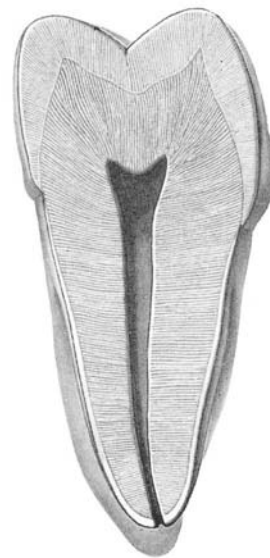

SECCION LINGUO-BUCAL
VISTA DISTAL

**TERCER MOLAR INFERIOR
DERECHO PERMANENTE**

TERCER MOLAR INFERIOR DERECHO **TIPO CUATRO-CUSPIDES** BOSQUEJO GRAFICO



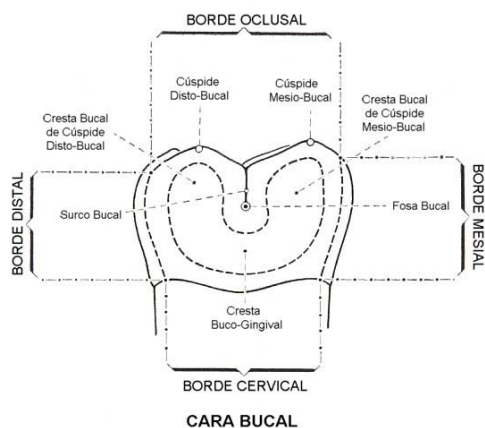

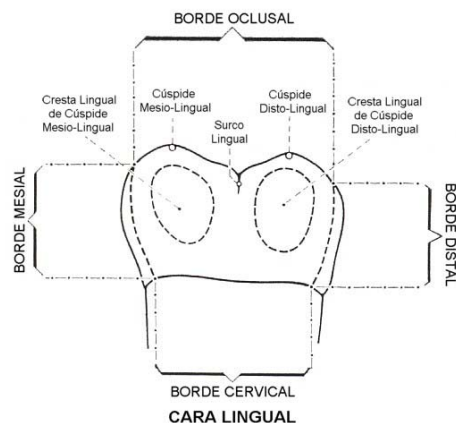

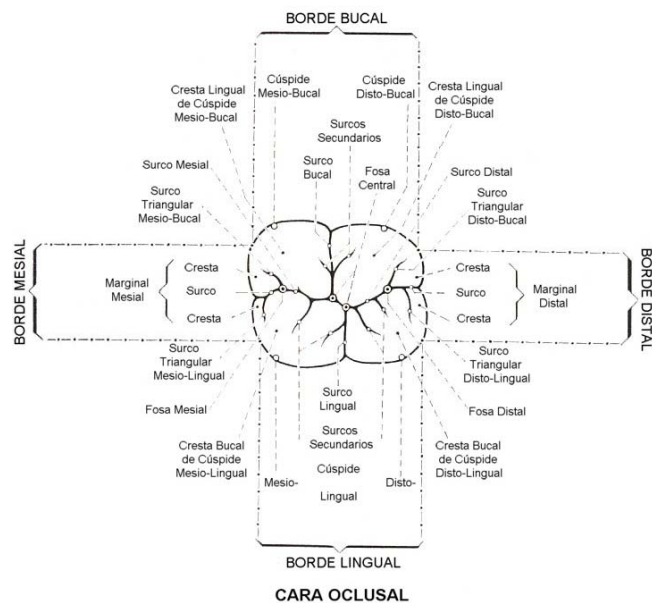

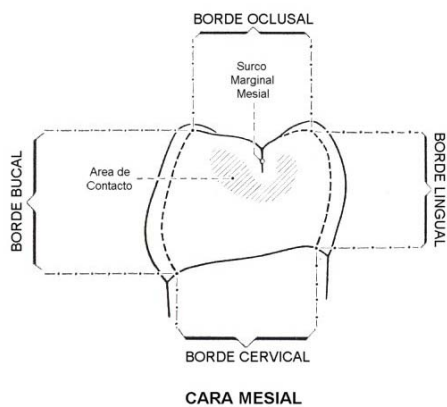

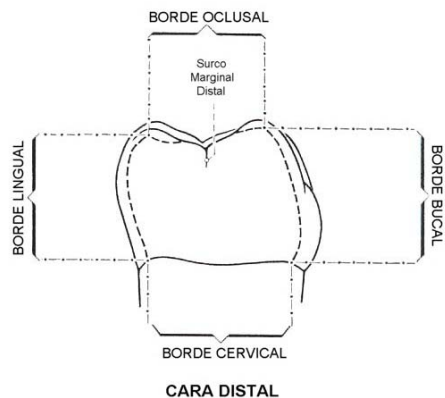

**TERCER MOLAR INFERIOR DERECHO
TIPO CUATRO - CUSPIDES**



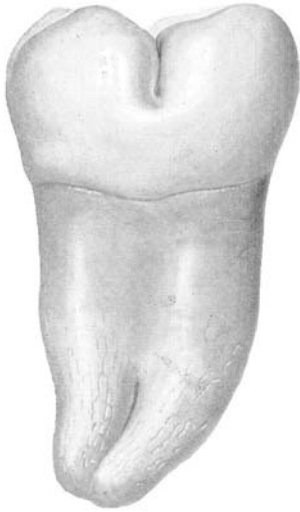

VISTA BUCAL



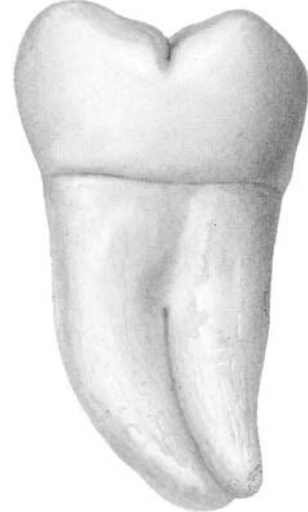

VISTA LINGUAL



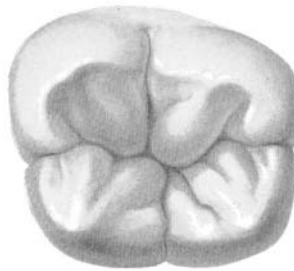

VISTA OCLUSAL

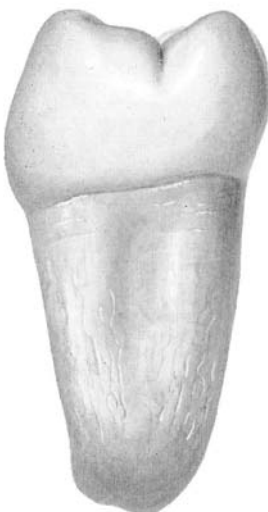

VISTA MESIAL



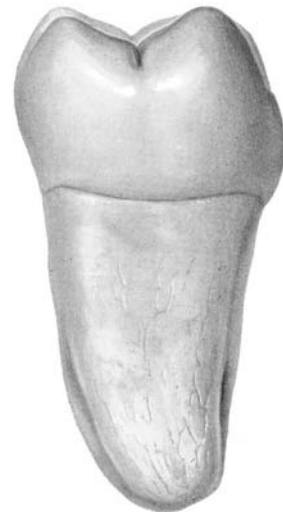

VISTA DISTAL

TERCER MOLAR INFERIOR DERECHO **TIPO CINCO-CUSPIDES** BOSQUEJO GRAFICO



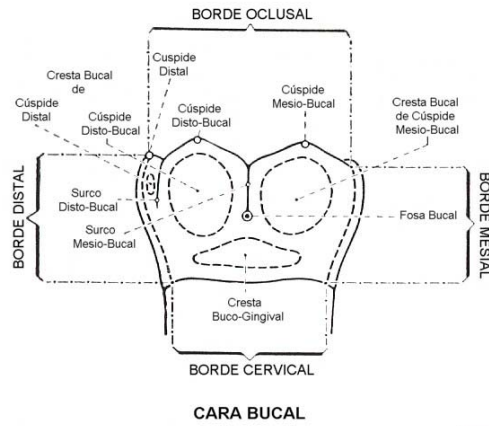

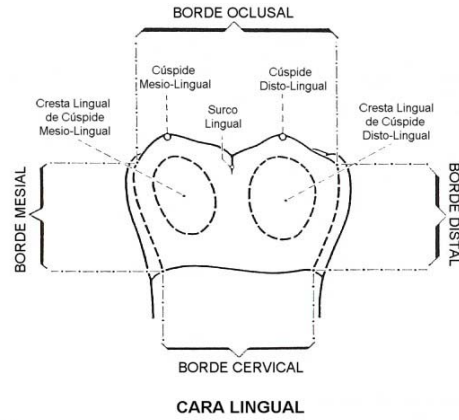

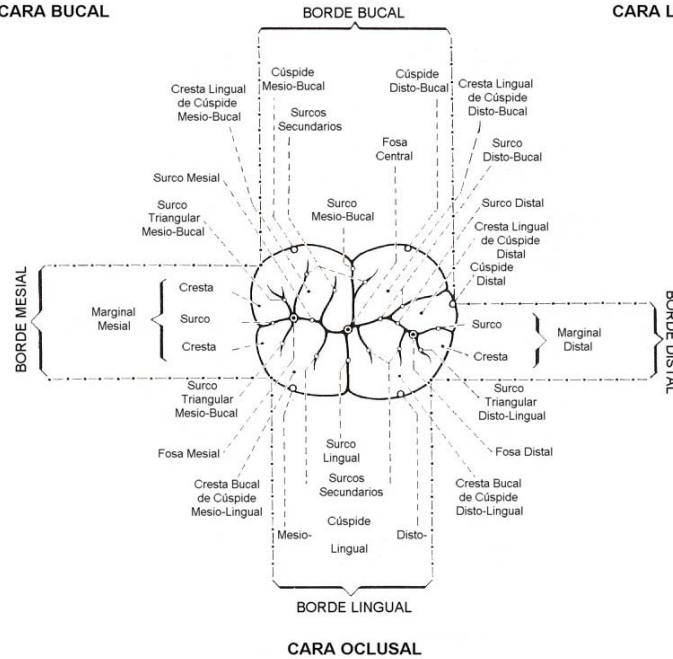

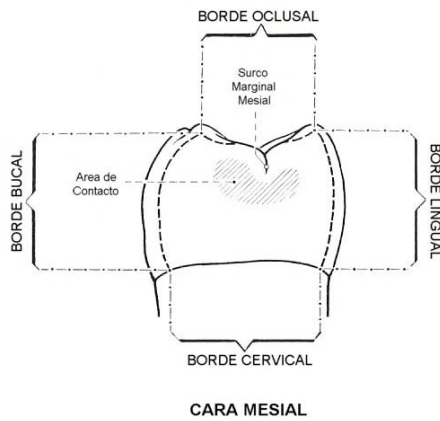

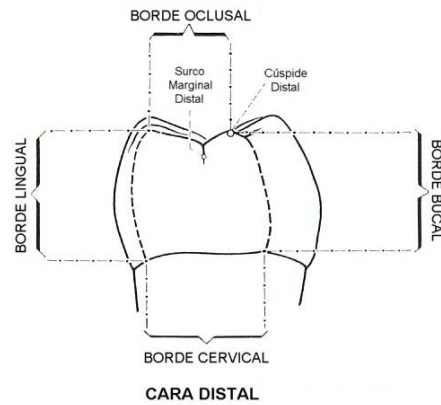

**TERCER MOLAR INFERIOR DERECHO
TIPO CINCO - CUSPIDES**



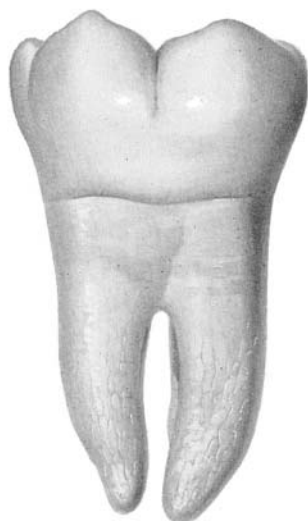

VISTA BUCAL



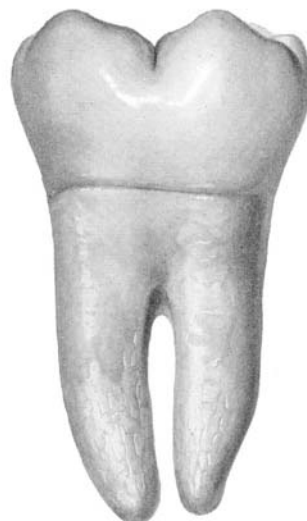

VISTA LINGUAL



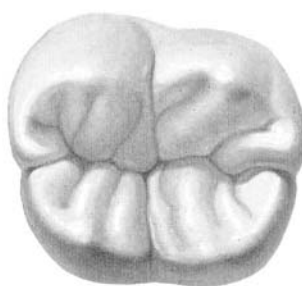

VISTA OCLUSAL

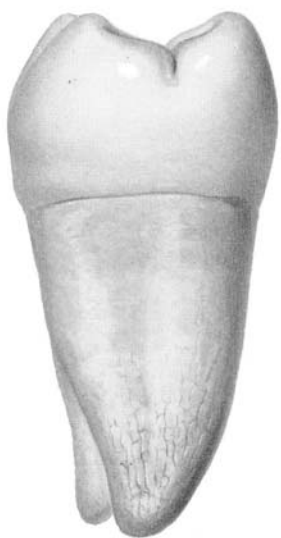

VISTA MESIAL



VISTA DISTAL

TERCER MOLAR INFERIOR DERECHO
CAMARA PULPAR



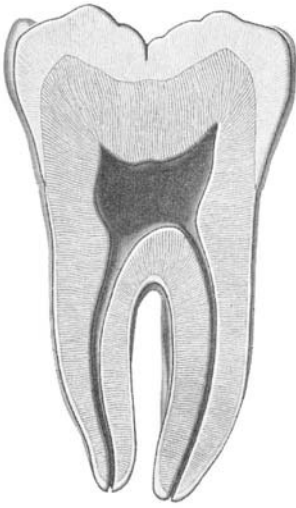

SECCION DISTO-MESIAL
VISTA BUCAL



SECCION MESIO-DISTAL
VISTA LINGUAL



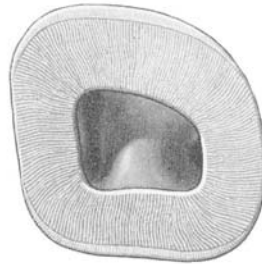

SECCION TRANSVERSAL
VISTA OCLUSAL



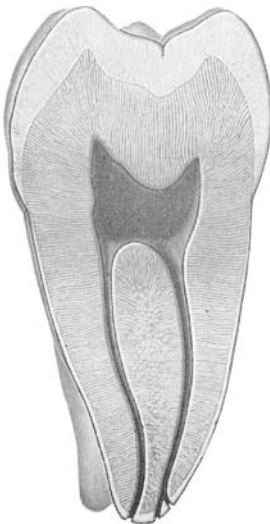

SECCION BUCO-LINGUAL
VISTA MESIAL



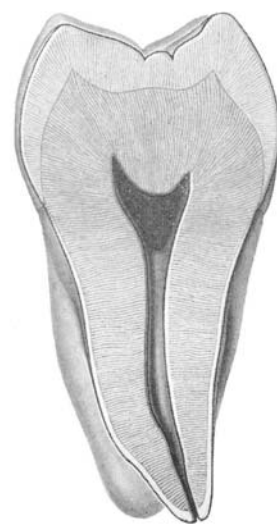

SECCION LINGUO-BUCAL
VISTA DISTAL

PARTE II

DENTADURA DECIDUA

V

INCISIVOS DECIDUOS

**INCISIVO CENTRAL SUPERIOR
DERECHO DECIDUO**

INCISIVO CENTRAL SUPERIOR DERECHO DECIDUO

BOSQUEJO GRAFICO



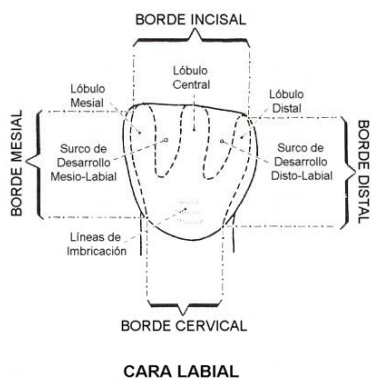

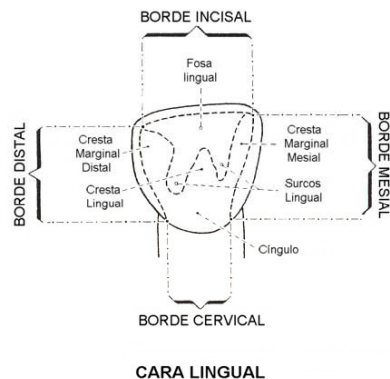

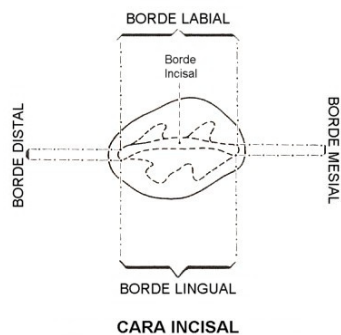

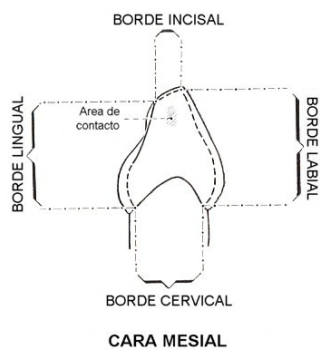

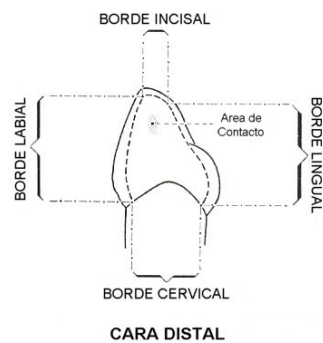

INCISIVO CENTRAL SUPERIOR DERECHO DECIDUO



VISTA LABIAL



VISTA LINGUAL



VISTA INCISAL



VISTA MESIAL



VISTA DISTAL

INCISIVO CENTRAL SUPERIOR DERECHO DECIDUO
CAMARA PULPAR



SECCION DISTO-MESIAL
VISTA LINGUAL



SECCION TRANSVERSAL
VISTA OCLUSAL



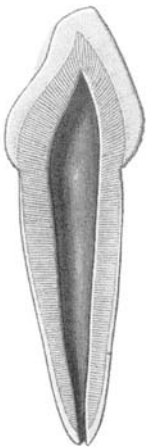

SECCION LINGUO-LABIAL
VISTA MESIAL

**INCISIVO LATERAL SUPERIOR
DERECHO DECIDUO**

INCISIVO LATERAL SUPERIOR DERECHO DECIDUO **BOSQUEJO GRAFICO**



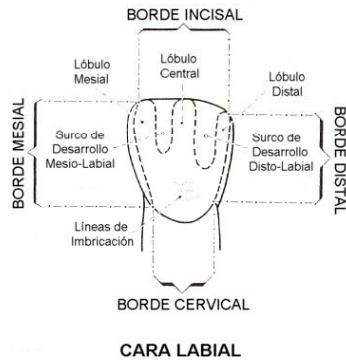

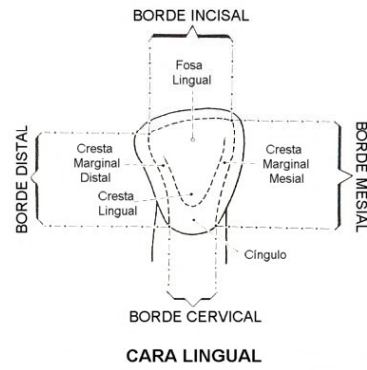

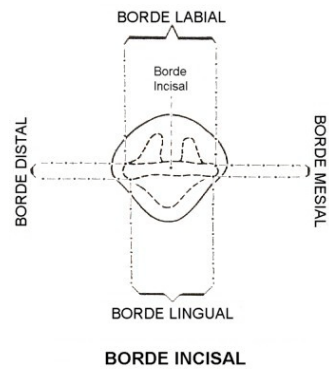

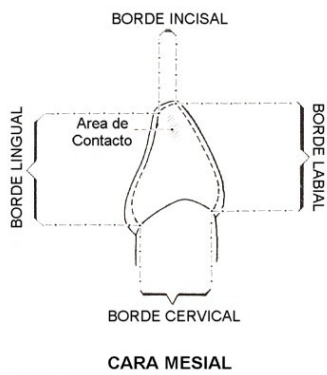

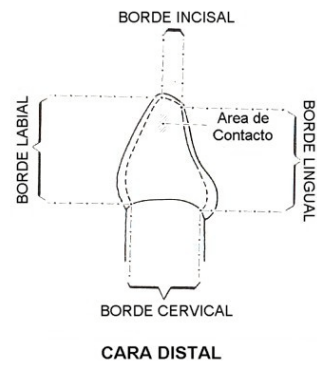

INCISIVO LATERAL SUPERIOR DERECHO DECIDUO



VISTA LABIAL



VISTA LINGUAL



VISTA INCISAL



VISTA MESIAL



VISTA DISTAL

INCISIVO LATERAL SUPERIOR DERECHO DECIDUO

CAMARA PULPAR



SECCION DISTO-MESIAL
VISTA LINGUAL



SECCION TRANSVERSAL
VISTA INCISAL



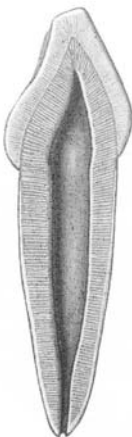

SECCION LINGUO-LABIAL
VISTA MESIAL

**INCISIVO CENTRAL INFERIOR
DERECHO DECIDUO**

INCISIVO CENTRAL INFERIOR DERECHO DECIDUO **BOSQUEJO GRAFICO**



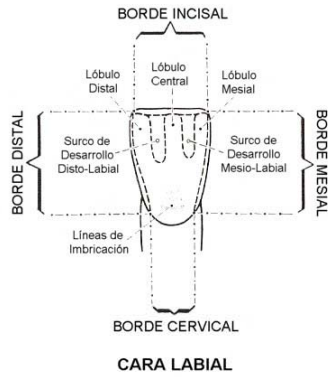

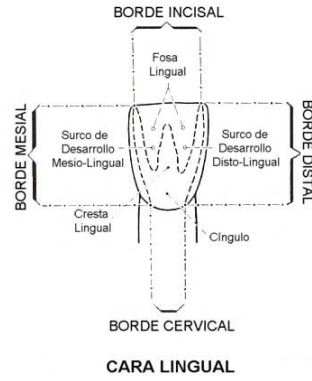

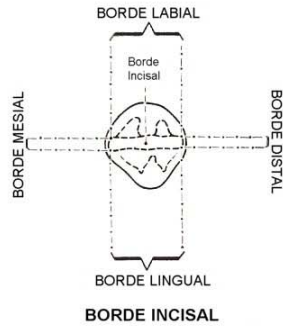

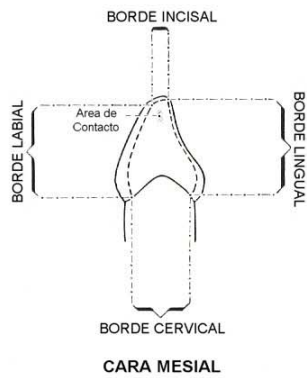

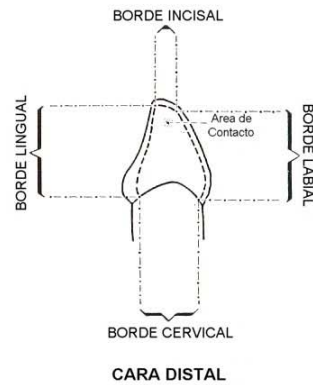

INCISIVO CENTRAL INFERIOR DERECHO DECIDUO



VISTA LABIAL



VISTA LINGUAL



VISTA INCISAL



VISTA MESIAL



VISTA DISTAL

INCISIVO CENTRAL INFERIOR DERECHO DECIDUO
CAMARA PULPAR



SECCION MESIO-DISTAL
VISTA LINGUAL



SECCION TRANSVERSAL
VISTA INCISAL

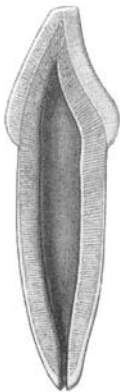

SECCION LABIO-LINGUAL
VISTA MESIAL

**INCISIVO LATERAL INFERIOR
DERECHO DECIDUO**

INCISIVO LATERAL INFERIOR DERECHO DECIDUO

BOSQUEJO GRAFICO



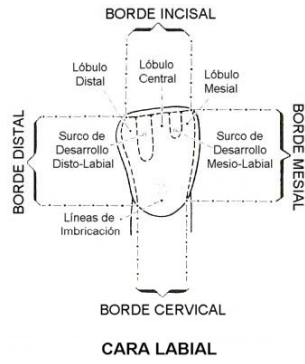

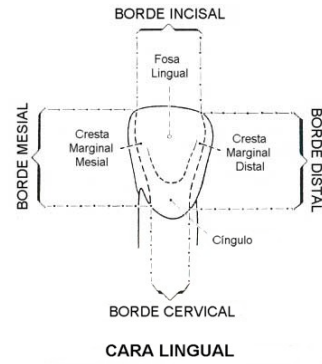

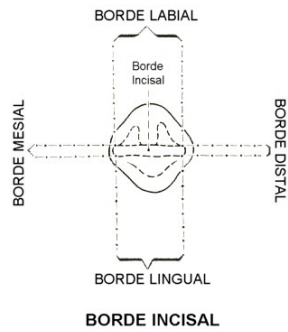

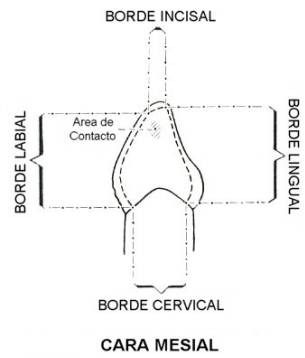

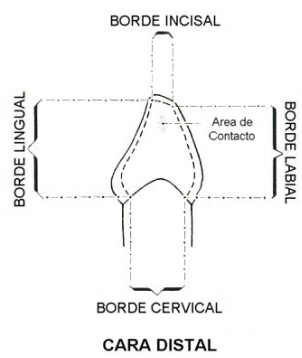

INCISIVO LATERAL INFERIOR DERECHO DECIDUO



VISTA LABIAL



VISTA LINGUAL



VISTA INCISAL



VISTA MESIAL



VISTA DISTAL

INCISIVO LATERAL INFERIOR DERECHO DECIDUO



SECCION MESIO-DISTAL
VISTA LINGUAL



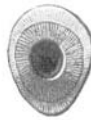

SECCION TRANSVERSAL
VISTA INCISAL



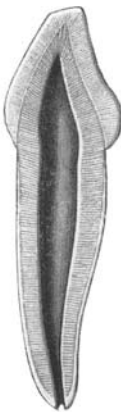

SECCION LABIO-LINGUAL
VISTA MESIAL

VI

CANINOS DECIDUOS

**CANINO SUPERIOR DERECHO
DECIDUO**

CANINO SUPERIOR DERECHO DECIDUO

BOSQUEJO GRAFICO



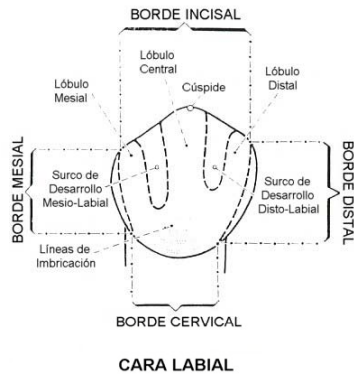

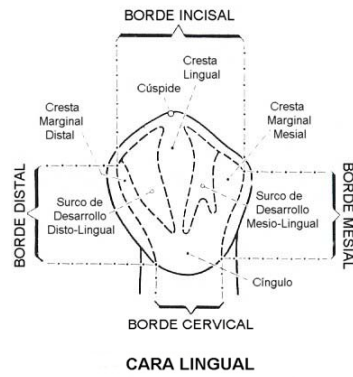

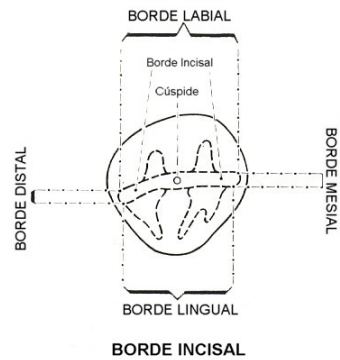

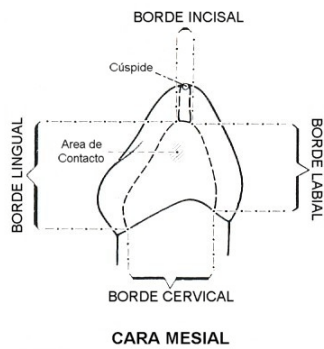

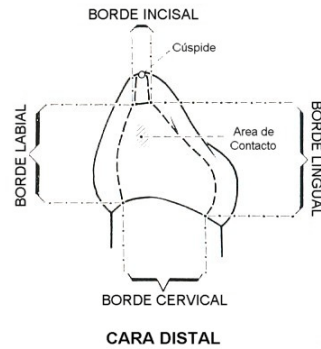

CANINO SUPERIOR DERECHO DECIDUO



VISTA LABIAL



VISTA LINGUAL



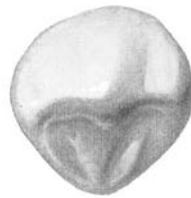

VISTA INCISAL

VISTA MESIAL



VISTA DISTAL

CANINO SUPERIOR DERECHO DECIDUO
CAMARA PULPAR



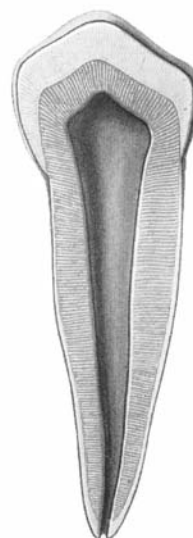

SECCION DISTO-MESIAL
VISTA LINGUAL



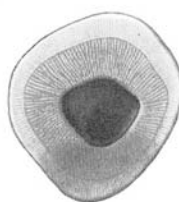

SECCION TRANSVERSAL
VISTA INCISAL

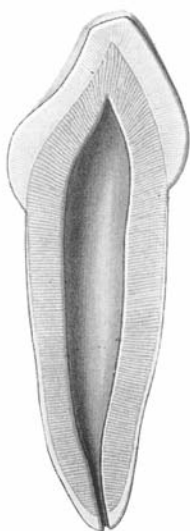

SECCION LINGUO-LABIAL
VISTA MESIAL

CANINO INFERIOR DERECHO DECIDUO

CANINO INFERIOR DERECHO DECIDUO

BOSQUEJO GRAFICO



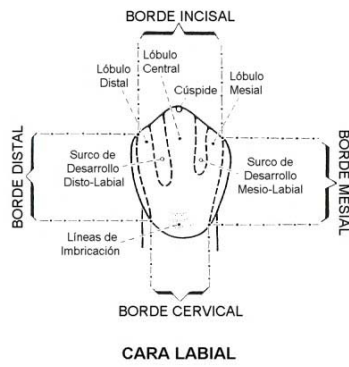

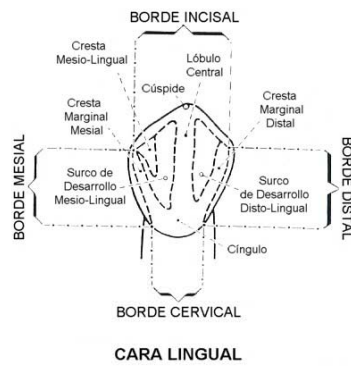

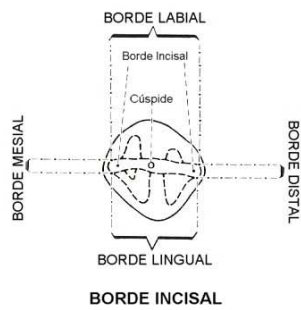

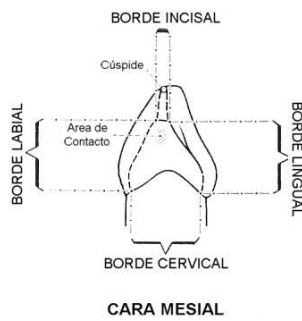

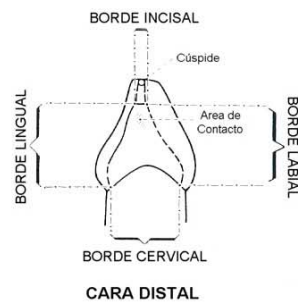

CANINO INFERIOR DERECHO DECIDUO



VISTA LABIAL



VISTA LINGUAL



VISTA INCISAL



VISTA MESIAL



VISTA DISTAL

CANINO INFERIOR DERECHO DECIDUO
CAMARA PULPAR



SECCION MESIO-DISTAL
VISTA LINGUAL



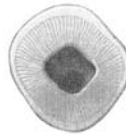

SECCION TRANSVERSAL
VISTA INCISAL



SECCION LABIO-LINGUAL
VISTA MESIAL

VII

MOLARES DECIDUOS

**PRIMER MOLAR SUPERIOR
DERECHO DECIDUO**

PRIMER MOLAR SUPERIOR DERECHO DECIDUO

BOSQUEJO GRAFICO



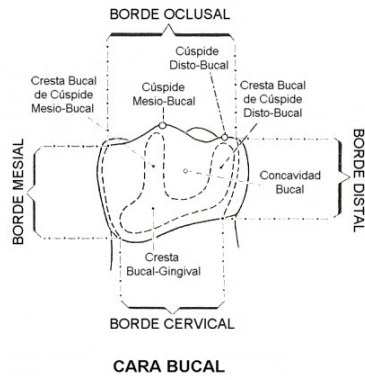

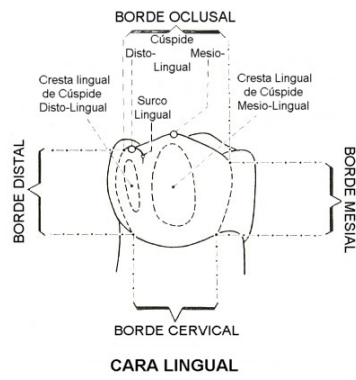

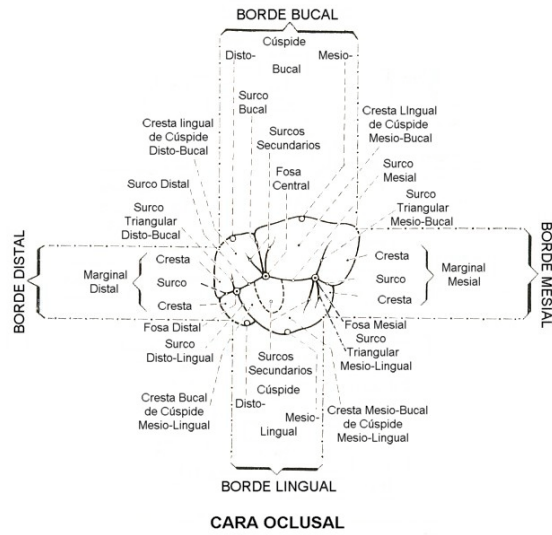

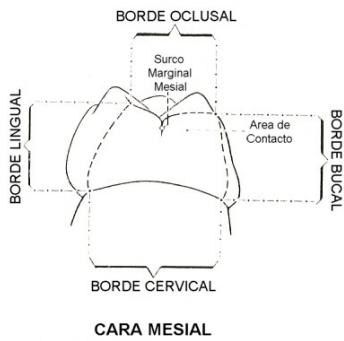

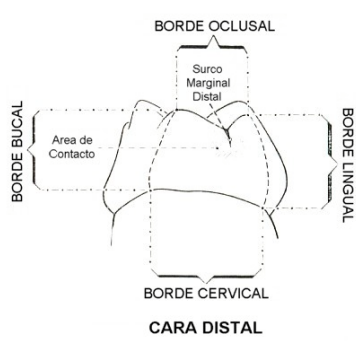

PRIMER MOLAR SUPERIOR DERECHO DECIDUO



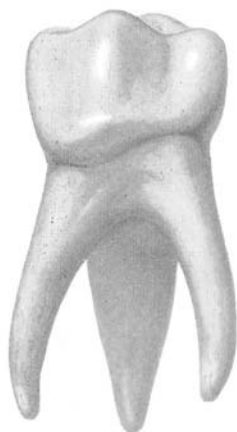

VISTA BUCAL



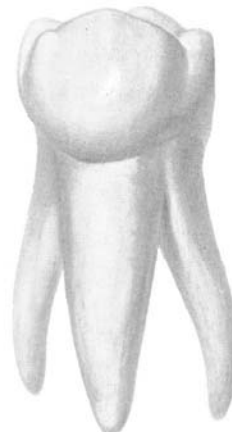

VISTA LINGUAL



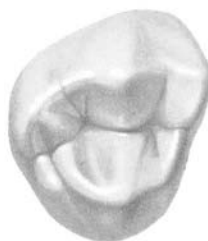

VISTA OCLUSAL



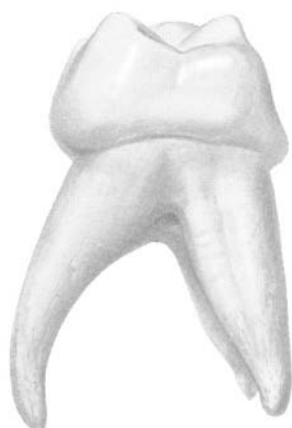

VISTA MESIAL



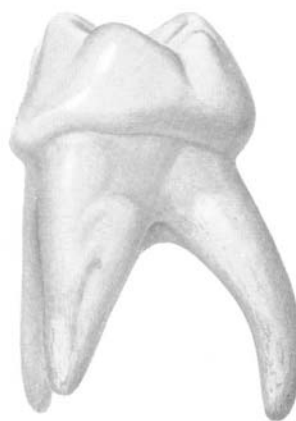

VISTA DISTAL

PRIMER MOLAR SUPERIOR DERECHO DECIDUO

CAMARA PULPAR



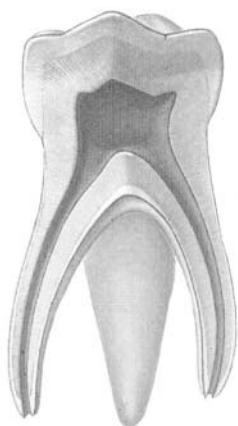

SECCION MESIO-DISTAL
VISTA BUCAL



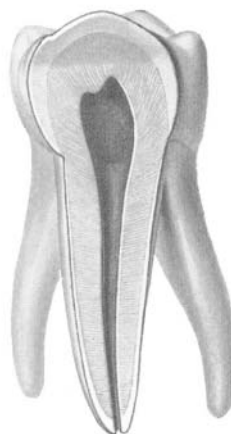

SECCION DISTO-MESIAL
VISTA LINGUAL



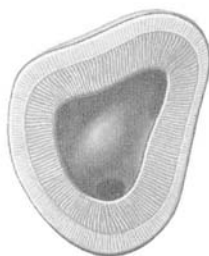

SECCION TRANSVERSAL
VISTA OCLUSAL



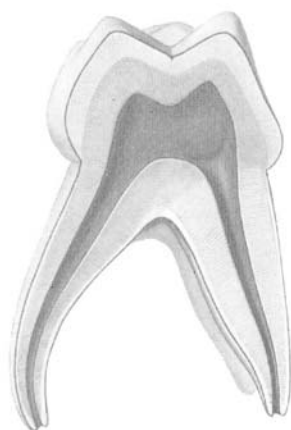

SECCION LINGUO-BUCAL
VISTA MESIAL

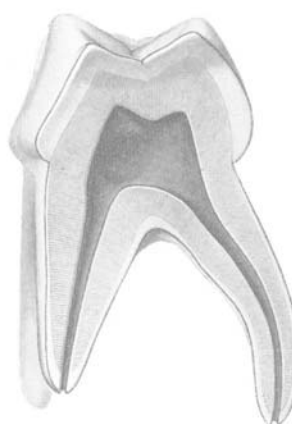

SECCION BUCO-LINGUAL
VISTA DISTAL

**SEGUNDO MOLAR SUPERIOR
DERECHO DECIDUO**

SEGUNDO MOLAR SUPERIOR DERECHO DECIDUO

BOSQUEJO GRAFICO



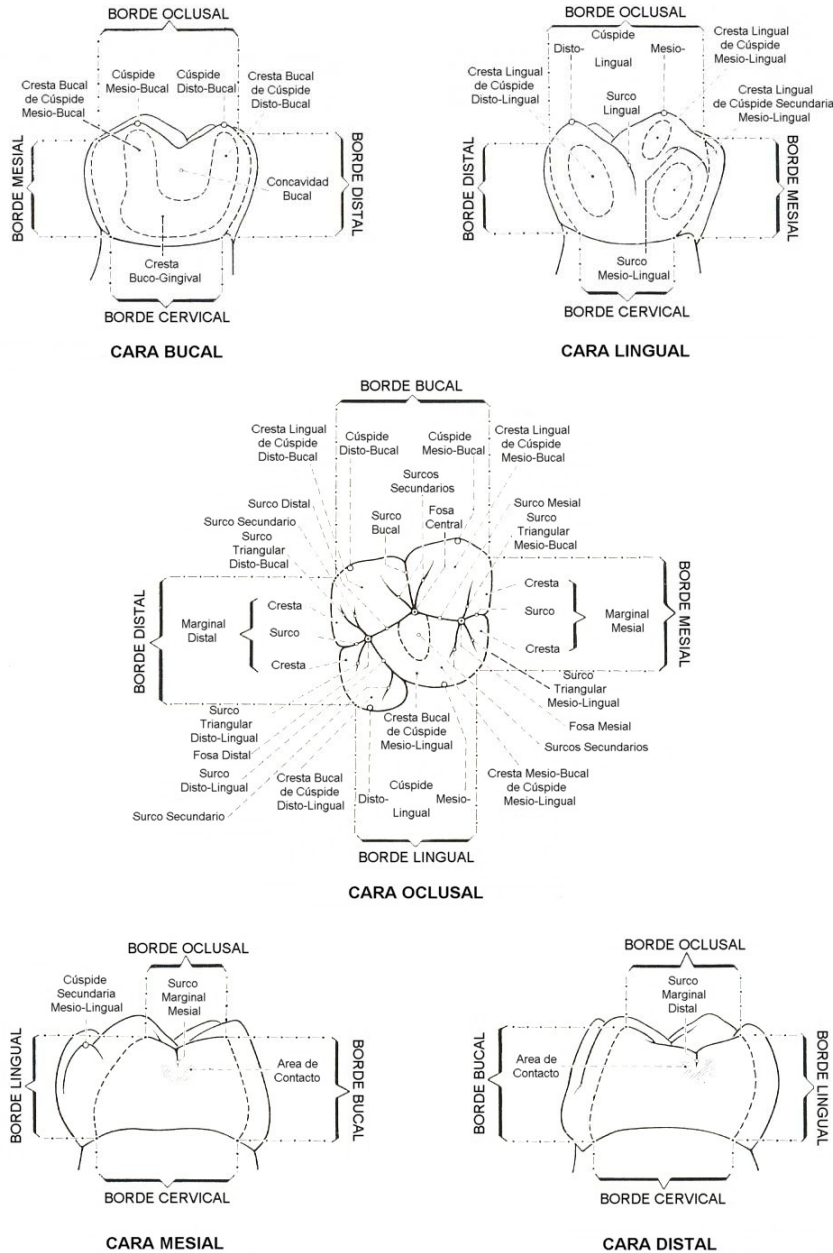

SEGUNDO MOLAR SUPERIOR DERECHO DECIDUO



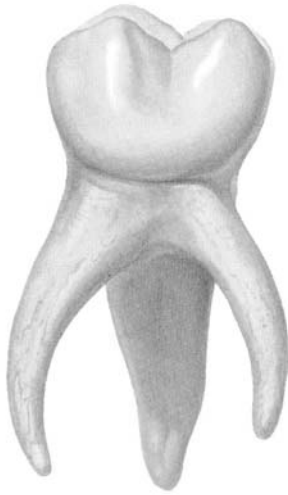

VISTA BUCAL



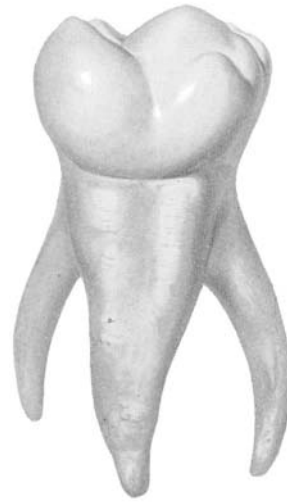

VISTA LINGUAL



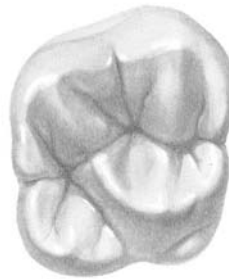

VISTA OCLUSAL



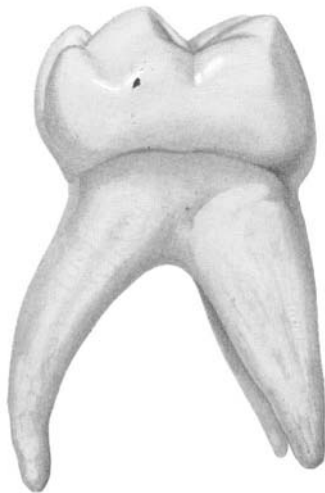

VISTA MESIAL



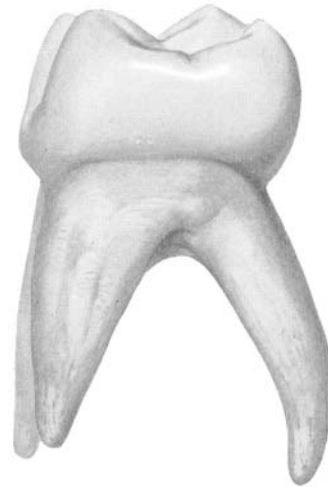

VISTA DISTAL

SEGUNDO MOLAR SUPERIOR DERECHO DECIDUO

CAMARA PULPAR



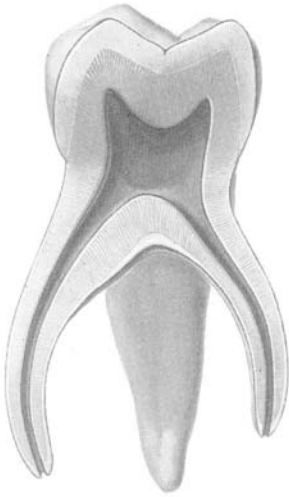

SECCION MESIO-DISTAL
VISTA BUCAL



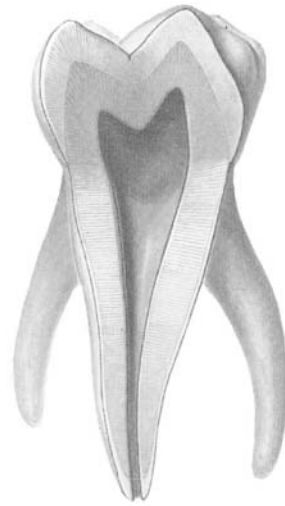

SECCION DISTO-MESIAL
VISTA LINGUAL



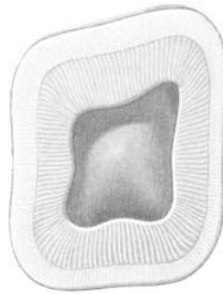

SECCION TRANSVERSAL
VISTA OCLUSAL



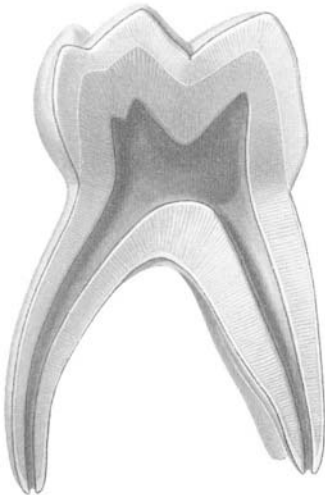

SECCION LINGUO-BUCAL
VISTA MESIAL

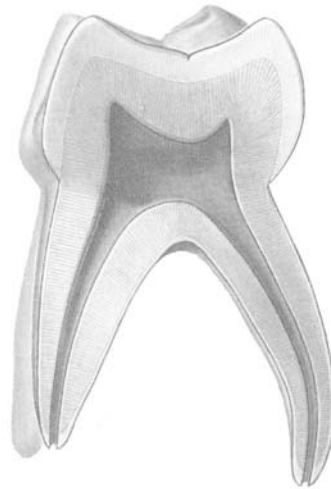

SECCION BUCO-LINGUAL
VISTA DISTAL

**PRIMER MOLAR INFERIOR
DERECHO DECIDUO**

PRIMER MOLAR INFERIOR DERECHO DECIDUO

BOSQUEJO GRAFICO



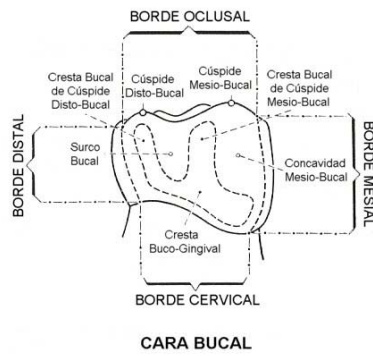

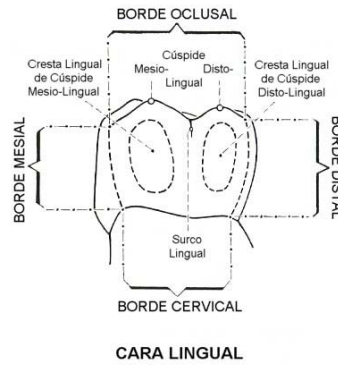

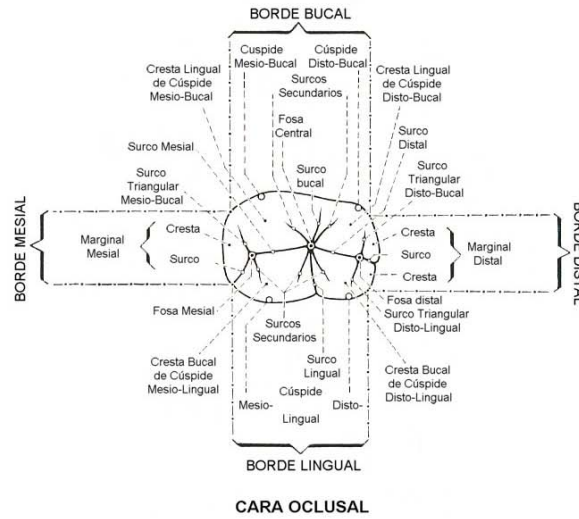

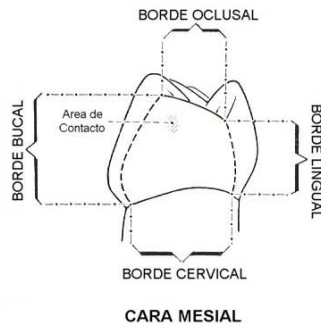

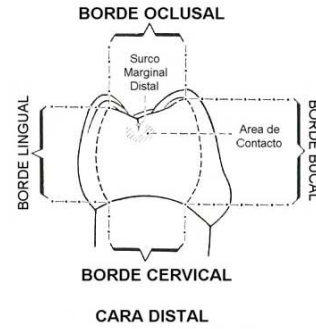

PRIMER MOLAR INFERIOR DERECHO DECIDUO



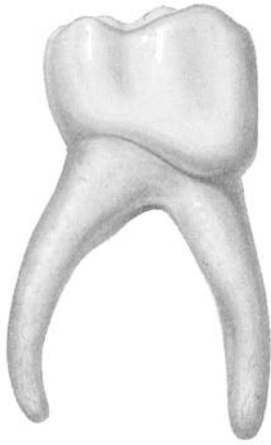

VISTA BUCAL



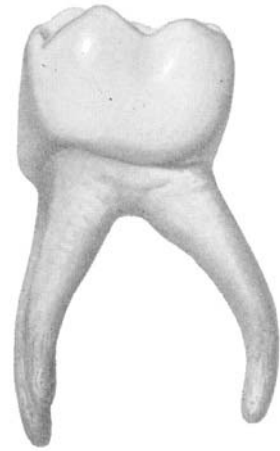

VISTA LINGUAL



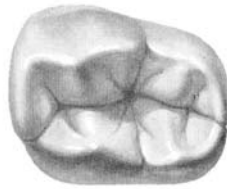

VISTA OCLUSAL



VISTA MESIAL



VISTA DISTAL

PRIMER MOLAR INFERIOR DERECHO DECIDUO

CAMARA PULPAR



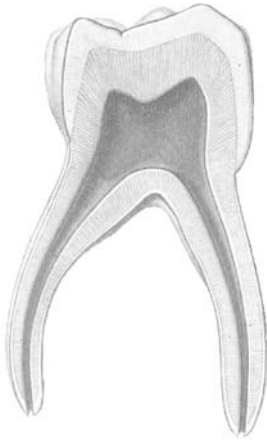

SECCION DISTO-MESIAL
VISTA BUCAL



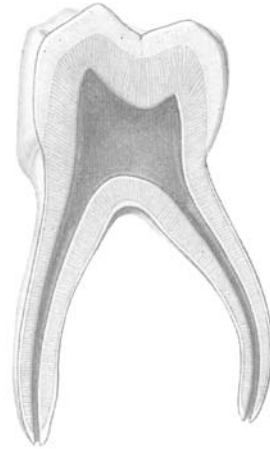

SECCION MESIO-DISTAL
VISTA LINGUAL



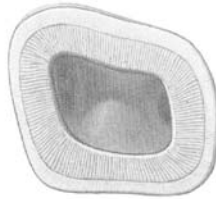

SECCION TRANSVERSAL
VISTA OCLUSAL



SECCION BUCO-LINGUAL
VISTA MESIAL

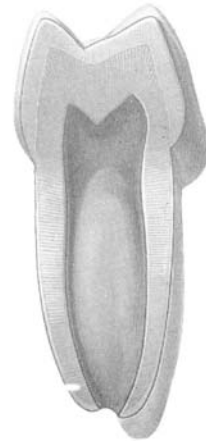

SECCION LINGUO-BUCAL
VISTA DISTAL

SEGUNDO MOLAR INFERIOR DERECHO DECIDUO

SEGUNDO MOLAR INFERIOR DERECHO DECIDUO

BOSQUEJO GRAFICO



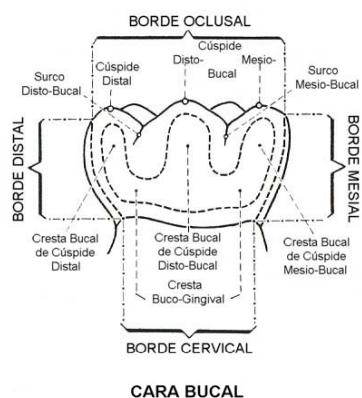

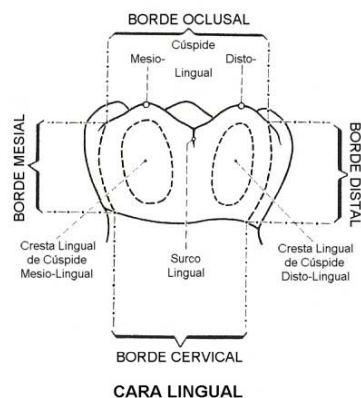

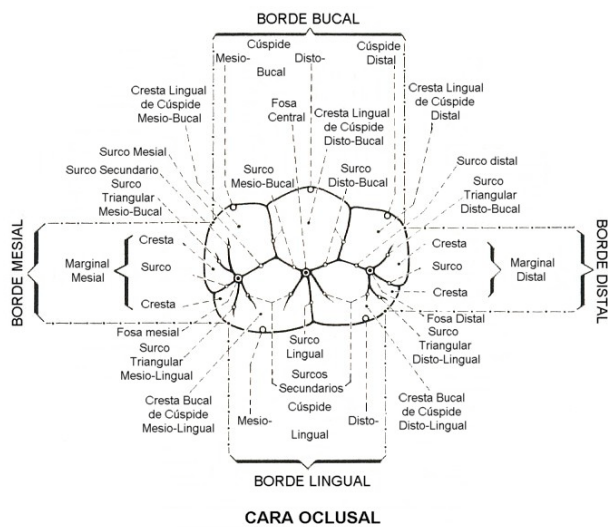

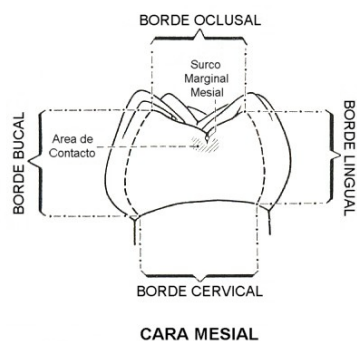

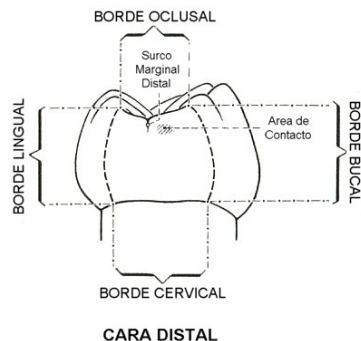

SEGUNDO MOLAR INFERIOR DERECHO DECIDUO



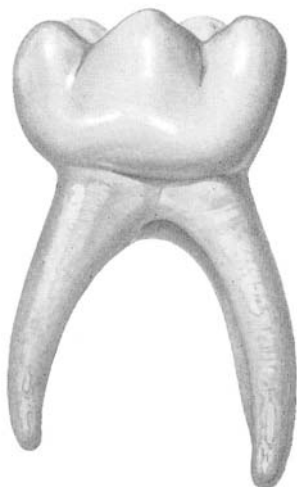

VISTA BUCAL



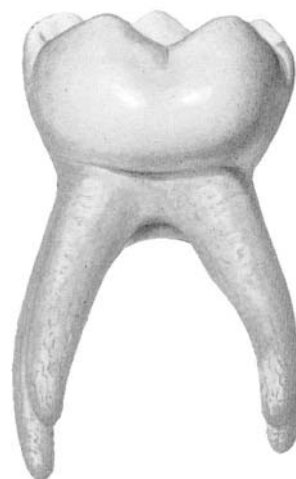

VISTA LINGUAL



VISTA OCLUSAL



VISTA MESIAL



VISTA DISTAL

SEGUNDO MOLAR INFERIOR DERECHO DECIDUO

CAMARA PULPAR



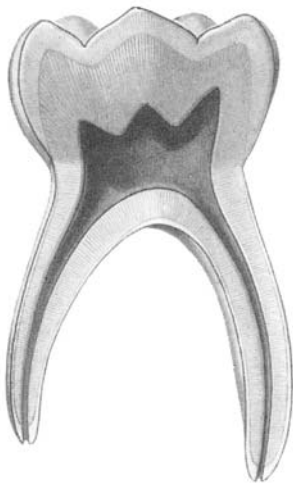

SECCION DISTO-MESIAL
VISTA BUCAL



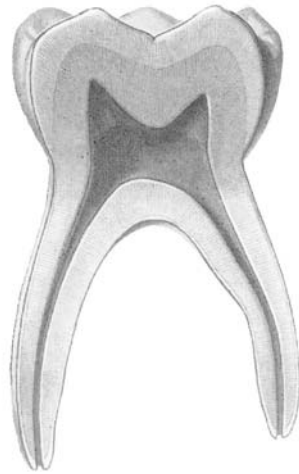

SECCION MESIO-DISTAL
VISTA LINGUAL



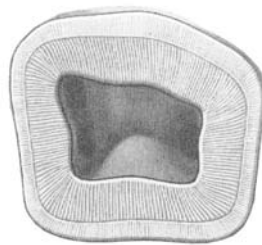

SECCION TRANSVERSAL
VISTA OCLUSAL



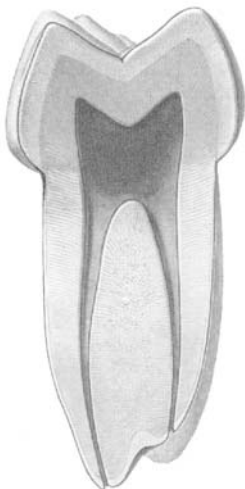

SECCION BUCO-LINGUAL
VISTA MESIAL



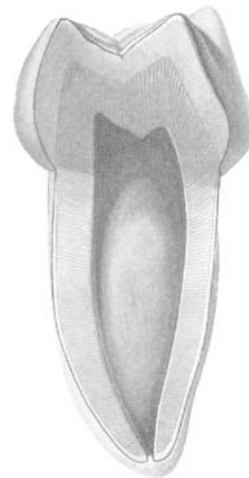

SECCION LINGUO-BUCAL
VISTA DISTAL